CASE REPORT

Open Access



Rapidly progressive psychotic symptoms triggered by infection in a patient with methylenetetrahydrofolate reductase deficiency: a case report

Shin Iida¹, Masataka Nakamura^{1*}, Shinya Asayama¹, Takenobu Kunieda¹, Satoshi Kaneko¹, Hitoshi Osaka² and Hirofumi Kusaka¹

Abstract

Background: Methylenetetrahydrofolate reductase (MTHFR) deficiency is a rare inborn error of metabolism inherited in autosomal recessive pattern and is associated with a wide spectrum of neurological abnormalities.

Case presentation: We herein describe a 15-year-old boy with MTHFR deficiency who presented with a slowly progressive decline of school performance and a spastic gait. Rapidly deteriorating psychosis and repetitive seizures triggered by a febrile infection prompted neurological investigation. He had significantly elevated total plasma homocysteine and urinary homocystine levels, as well as a decreased plasma methionine level. Brain magnetic resonance imaging (MRI) revealed leukoencephalopathy. DNA gene sequencing showed c.446_447 del GC ins TT and c.137G > A, and c.665C > T heterozygous mutations in the MTHFR gene of the patient. Oral administration of betaine drastically improved his clinical symptoms within a few months. After 8 months of treatment, his total plasma homocysteine level moderately decreased; and the plasma methionine concentration became normalized. Furthermore, the white matter lesions on MRI had disappeared.

Conclusion: This patient demonstrates the possibility that MTHFR deficiency should be considered in mentally retarded adolescents who display an abnormally elevated plasma level of homocysteine in association with progressive neurological dysfunction and leukoencephalopathy. Febrile infections may be an aggravating factor in patients with MTHFR deficiency.

Keywords: MTHFR, Betaine, Spastic paraplegia, Psychosis, Leukoencephalopathy

Background

5,10-Methylenetetrahydrofolate reductase (MTHFR) deficiency is a rare autosomal recessive disease. The enzyme MTHFR catalyzes the conversion of 5,10-methylenetetrahydrofolate to 5-methyltetrahydrofolate, which serves as a methyl donor in the remethylation of homocysteine to methionine (Fig. 1). Therefore, patients with this deficiency show hyperhomocysteinemia, hypomethioninaemia and usually low folate levels. A broad spectrum of clinical symptoms can appear neonatally, in early or late childhood, or even in the adult. The infantile presentation is the most clinically severe and includes hypotonia, seizures, apneas and/or coma. Adolescents or adults may present with mental retardation, motor and gait disturbance, seizures, psychiatric manifestations, and thrombosis [1]. We herein report the case of a 15-year-old patient with MTHFR deficiency presenting with a slowly progressive mental decline and spastic paraplegia, followed by rapidly progressive psychosis and repetitive seizures triggered by infection that successfully responded to betaine treatment.

* Correspondence: nakamuma@hirakata.kmu.ac.jp

¹Department of Neurology, Kansai Medical University, 2-5-1, Shinmachi, Hirakata, Osaka 5731010, Japan

Full list of author information is available at the end of the article



© The Author(s). 2017 **Open Access** This article is distributed under the terms of the Creative Commons Attribution 4.0 International License (http://creativecommons.org/licenses/by/4.0/), which permits unrestricted use, distribution, and reproduction in any medium, provided you give appropriate credit to the original author(s) and the source, provide a link to the Creative Commons license, and indicate if changes were made. The Creative Commons Public Domain Dedication waiver (http://creativecommons.org/publicdomain/zero/1.0/) applies to the data made available in this article, unless otherwise stated.

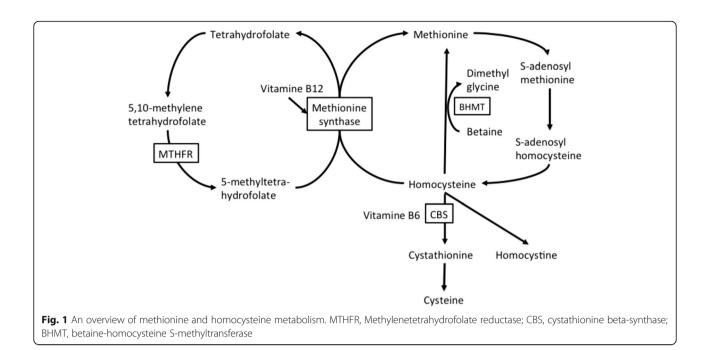

Case presentation

A 15-year-old Japanese boy was referred to our hospital for rapidly progressive psychiatric and neurological symptoms. His growth and development had been normal until the age of 11, when he began to experience academic difficulties.

At the age of 13 years, he visited a local hospital because of a 6-month history of slowly progressive difficulty in walking. Neurological examination revealed a spastic gait and marked lower limb hyper-reflexia. However, brain and spinal magnetic resonance imaging (MRI) showed no abnormalities. His total plasma homocysteine level was 216 nmol/ml (normal, 3.7-12.5 nmol/ml); and serum folic acid and cobalamine levels were 1.7 ng/ml (normal, 3.6–12.9 ng/ml) and 397 pg/ml (normal, 233–914 pg/ml), respectively. The plasma concentrations of very-longchain fatty acids were all within normal limits. Based on a tentative diagnosis of subacute combined degeneration of the spinal cord secondary to folic acid deficiency, folic acid (15 mg/day) therapy was started. However, his gait disturbance gradually worsened.

At the age of 15 years, he began to show deficits in motivation and effort. One week later, he was immediately admitted to a hospital because of a high fever and acute diarrhea with vomiting caused by viral gastroenteritis that had started the previous evening. After admission, he rapidly developed psychotic symptoms, particularly delusions and auditory hallucinations. His general condition was improved by rehydration, and he was discharged 3 days later with a diagnosis of hospital-induced delirium. However, his psychotic symptoms, such as depression, delusions, hallucinations, and anorexia, worsened over the next 2 weeks. Furthermore, he experienced several episodes of generalized convulsions, for which levetiracetam was prescribed (1000 mg/day). He was repeatedly in and out of another local hospital because of dehydration due to a refusal to eat caused by his psychotic state or convulsions. He was treated with risperidone for a month, but still suffered from delusions, hallucination, and failure to eat. A brain MRI showed generalized atrophy and hyperintensity in the white matter around the posterior horns of the lateral ventricles on T2-weighted and fluidattenuated inversion recovery (FLAIR) images (Fig. 2a-c). An electroencephalogram showed a diffusely low-amplitude background activity without epileptic discharge. The results of a nerve conduction study and biochemical examination including lysosomal enzymatic activities were both normal. He became severely apathetic and bedridden within two months after infectious gastroenteritis. Therefore, he was transferred to our hospital for further investigation.

On admission, no abnormal facial appearance or skeletal anomalies were noted. Neurological examination revealed a fluctuating level of consciousness with confusion, delusion, and abnormal behavior. Cranial nerves were normal. Marked spasticity of the lower limbs was noticed, with hyper-reflexia in both arms and legs. There was also sustained clonus at the ankles following sudden passive dorsiflexion of the foot. However, pathological reflexes (Babinski and Chaddock signs) were negative. Serum folic acid and cobalamine levels were elevated (more than 20 ng/ml and 1120 pg/ml, respectively). Plasma amino acid analysis showed an elevated level of total homocysteine (229.9 nmol/ml) and a decreased methionine

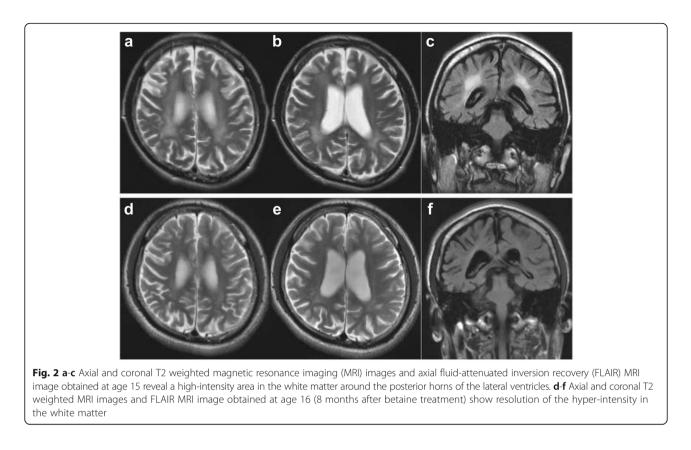

level (10.9 nmol/ml; normal, 19.2-32.7 nmol/ml). Cerebrospinal fluid analysis indicated normal values. Gas chromatographic-mass spectrometric urinary metabolome analysis revealed a markedly elevated urinary homocystine level of 19.7 mmol/mol total creatinine (normal, not detected) and undetectable urinary methionine levels (-3.0 standard deviation; SD). His urinary methylmalonic acid level was normal (-0.3 SD). These results of the amino acid analyses were highly suggestive of MTHFR deficiency. Therefore, MTHFR gene sequencing was undertaken; and the results showed compound heterozygous mutations c.446_447 del GC ins TT (p.Gly149Val) and c.137G > A (p.Arg46Gln). In addition, heterozygous c. 665C > T (p.Ala222Val) polymorphism was noted. Multivitamins including vitamins B1, B6, and B12 (750 µg/day) as well as folic acid were administered. Subsequently, oral substitution treatment with betaine was initiated at a dosage of 3 g/day, which was slowly increased to 9 g/day. Over a few months, consciousness, delusion, and abnormal behavior dramatically improved, and he became able to sit in a wheelchair. After 8 months of therapy, the earlier white matter hyperintensities on T2-weighted and FLAIR images had resolved (Fig. 2d-f). Moreover, his total plasma homocysteine level had decreased to around half of its initial value (91.2 nmol/ml); and the plasma methionine level had normalized (20.4 nmol/ml). Thereafter, low specific activity of MTHFR was observed in skin fibroblasts cultured from the patient (2.8 nmol/h/mg protein; normal control values in 75 normal subjects, $25.3 \pm$ 8.9 nmol/h/mg protein). MTHFR gene sequencing of his mother revealed mutation c.137G > A and polymorphism c. 665C > T, both in the heterozygous state. Following 2 years of clinical follow-up, the patient had no psychiatric symptoms (apathy, delusion or hallucination) or relapse, and he became able to stand up and walk with the aid of a walker.

Discussion

Our patient had two compound missense mutations, c.446_447 del GC ins TT and c.137G > A, in the heterozygous state in addition to a c. 665C > T functional polymorphism. The tandem missense mutation c.446_447 del GC ins TT had already been described in Japanese patients with MTHFR deficiency [2–4]. These patients had a homozygous or heterozygous mutation and displayed decreased MTHFR activity. The MTHFR gene polymorphism c. 665C > T is also known to be associated with reduced enzyme activity [5]. Genetic analysis of the present patient's mother revealed the presence of c.137G > A and c. 665C > T, indicating that pathogenicity of our patient could have been due to the combined effect of tandem missense mutation c.446_447 del GC ins TT and common polymorphism c. 665C > T.

Newborn screening for homocystinuria is based on the identification of an increased level of plasma methionine. MTHFR deficiency causes a low methionine level and is therefore not detected by current screening. Unless clinicians maintain a high index of suspicion and are aware of varied clinical presentations, this diagnosis is often missed. The clinical presentation and age at onset of MTHFR deficiency varies greatly depending on the degree of enzyme deficiency [6]. Patients with severe MTHFR deficiency (0-20% residual enzyme activity) in infancy or adolescence present with developmental delay, severe mental retardation, motor and gait dysfunction, seizures, psychiatric disturbances, and other neurological abnormalities. Our patient displayed decreased MTHFR activity (11% of control activity) and had a clinical pattern and age at presentation consistent with a severe deficiency.

Previously, rapidly deteriorating psychosis was reported in the case of adolesecent- or adult-onset MTHFR deficiency [7-10]. The reason for rapid deterioration in these patients is not known; but the lack of dietary supplements, the use of nitrous oxide during general anesthesia, and long-term use of the antiepileptic drug phenytoin have been reported as risk factors for acute neurological deterioration [3, 11]. So, we speculate that the change in nutritional status through reductions in dietary intake and intestinal absorption due to gastroenteritis might have been responsible for the rapid deterioration seen in our patient. Moreover, prolonged undernutrition due to refusal to eat could have aggravated his psychiatric symptoms. Another possible cause is that the common MTHFR gene polymorphism (c. 665C > T) increases the thermolability of the enzyme [5]. Thus, a high fever may potentially worsen psychiatric symptoms by causing inactivation of the enzyme activity. Therefore, febrile infections may be an aggravating factor in patients with MTHFR deficiency.

The biochemical therapeutic goals in MTHFR deficiency are aimed at reducing plasma homocysteine and normalizing methionine levels. Betaine is an endogenous catabolite of choline, and high doses of betaine are the mainstay of therapy for patients with MTHFR deficiency. The beneficial effect of betaine is mediated through betaine-homocysteine methyltransferase with the use of an alternate methyl donor for remethylation of homocysteine to methionine (Fig. 1) [12]. Indeed, betaine supplementation has been shown to decrease homocysteine levels and normalize methionine levels in patients with MTHFR deficiency [12]. Folic acid and supplementation with vitamins B6 and B12 also play key roles in converting homocysteine into methionine. As expected in our case, the supplementation with betaine and multi-vitamins resulted in a moderate decrease in the level of total plasma homocysteine and normalization of plasma methionine, that were associated with the disappearance of psychosis and leukoencephalopathy and the recovery of motor functions.

Conclusions

We reported the case of a school-aged boy with severe MTHFR deficiency who presented with a slowly progressive mental decline and spastic paraplegia and who later developed rapidly progressive psychosis and repetitive seizures following infectious gastroenteritis. Patients with MTHFR deficiency are sensitive to febrile infections, which may trigger new-onset neurological or psychic symptoms, or worsen existing symptoms. Since MTHFR deficiency is one of the treatable metabolic disorders not identified by current newborn mass screening, we should consider the possibility of MTHFR deficiency in adolescents with mental retardation who display abnormally elevated homocysteine in association with progressive neurological or psychiatric dysfunction and leukoencephalopathy.

Abbreviations

FLAIR: Fluid-attenuated inversion recovery; MRI: Magnetic resonance imaging; MTHFR: Methylenetetrahydrofolate reductase; SD: Standard deviation

Acknowledgements

We thank Dr. med. Matthias Baumgartne (Division for Metabolic Disease, University Children's Hospital Zurich) and Dr. Tomiko Kuhara (Japan Clinical Metabolomics Institute) for measurement of the MTHFR enzyme activity and metabolomics analysis, respectively.

Funding

We received no funding support.

Availability of data and materials

All data are contained in the manuscript.

Authors' contributions

SI wrote the draft manuscript. MN acquired the data, drafted the manuscript, created the figure, and revised the manuscript. SA and TK were involved in drafting of the manuscript. SK, HO, and HK revised the manuscript for important intellectual content. All authors read and approved the final manuscript.

Competing interests

The authors declare that they have no competing interests.

Consent for publication

Written informed consent was obtained from the patient and his parent for publication of this Case report and any accompanying images. A copy of the written consent is available for review by the Editor of this journal.

Ethics approval and consent to participate

As this case report does not meet the definition of human research, the authors declare that ethics approval was not required for this case report.

CARE checklist

We adhered to the CARE guidelines for case reports.

Author details

¹Department of Neurology, Kansai Medical University, 2-5-1, Shinmachi, Hirakata, Osaka 5731010, Japan. ²Department of Pediatrics, Jichi Medical School, 3311-1, Yakushiji, Shimotsuke-shi, Tochigi 3290498, Japan.

Received: 16 December 2016 Accepted: 20 February 2017 Published online: 28 February 2017

References

 Ogierde Baulny H, Gérard M, Saudubray JM, Zittoun J. Remethylation defects: guidelines for clinical diagnosis and treatment. Eur J Pediatr. 1998;157 Suppl 2:S77–83.

- Tsuji M, Takagi A, Sameshima K, Iai M, Yamashita S, Shinbo H, et al. 5,10-Methylenetetrahydrofolate reductase deficiency with progressive polyneuropathy in an infant. Brain Dev. 2011;33:521–4.
- Arai M, Osaka H. Acute leukoencephalopathy possibly induced by phenytoin intoxication in an adult patient with methylenetetrahydrofolate reductase deficiency. Epilepsia. 2011;52:e58–61.
- Yano H, Nakaso K, Yasui K, Wakutani Y, Nakayasu H, Kowa H, et al. Mutations of the MTHFR gene (428C > T and [458G > T + 459C > T]) markedly decrease MTHFR enzyme activity. Neurogenetics. 2004;5:135–40.
- Frosst P, Blom HJ, Milos R, Goyette P, Sheppard CA, Matthews RG, et al. A candidate genetic risk factor for vascular disease: a common mutation in methylenetetrahydrofolate reductase. Nat Genet. 1995;10:111–3.
- Goyette P, Frosst P, Rosenblatt DS, Rozen R. Seven novel mutations in the methylenetetrahydrofolate reductase gene and genotype/phenotype correlations in severe methylenetetrahydrofolate reductase deficiency. Am J Hum Genet. 1995;56:1052–9.
- Freeman JM, Finkelstein JD, Mudd SH. Folate-responsive homocystinuria and "schizophrenia". A defect in methylation due to deficient 5,10-methylenetetrahydrofolate reductase activity. N Engl J Med. 1975;292:491–6.
- Birnbaum T, Blom HJ, Prokisch H, Hartig M, Klopstock T. Methylenetetrahydrofolate reductase deficiency (homocystinuria type II) as a rare cause of rapidly progressive tetraspasticity and psychosis in a previously healthy adult. J Neurol. 2008;255:1845–6.
- Michot JM, Sedel F, Giraudier S, Smiejan JM, Papo T. Psychosis, paraplegia and coma revealing methylenetetrahydrofolate reductase deficiency in a 56-year-old woman. J Neurol Neurosurg Psychiatry. 2008;79:963–4.
- Pasquier F, Lebert F, Petit H, Zittoun J, Marquet J. Methylenetetrahydrofolate reductase deficiency revealed by a neuropathy in a psychotic adult. J Neurol Neurosurg Psychiatry. 1994;57:765–6.
- Selzer RR, Rosenblatt DS, Laxova R, Hogan K. Adverse effect of nitrous oxide in a child with 5,10-methylenetetrahydrofolate reductase deficiency. N Engl J Med. 2003;349:45–50.
- Strauss KA, Morton DH, Puffenberger EG, Hendrickson C, Robinson DL, Wagner C, et al. Prevention of brain disease from severe 5,10-methylenetetrahydrofolate reductase deficiency. Mol Genet Metab. 2007;91:165–75.

Submit your next manuscript to BioMed Central and we will help you at every step:

- We accept pre-submission inquiries
- Our selector tool helps you to find the most relevant journal
- We provide round the clock customer support
- Convenient online submission
- Thorough peer review
- Inclusion in PubMed and all major indexing services
- Maximum visibility for your research

Submit your manuscript at www.biomedcentral.com/submit

