# **CASE REPORT**

# **Open Access**



# Hopkins syndrome following the first episode of bronchial asthma associated with enterovirus D68: a case report

Fumie Hayashi<sup>1</sup>, Shintaro Hayashi<sup>1</sup>, Dai Matsuse<sup>1</sup>, Ryo Yamasaki<sup>1</sup>, Keiji Yonekura<sup>2</sup> and Jun-ichi Kira<sup>1\*</sup>

# Abstract

**Background:** Hopkins syndrome (HS) is a rare disorder presenting with acute flaccid paralysis of the limbs following an asthma attack. Neurologists encounter a diagnostic challenge if patients without a history of bronchial asthma develop neurologic features mimicking HS following acute respiratory distress. We report a case of HS occurring after a first episode of bronchial asthma associated with enterovirus D68 infection.

**Case presentation:** A 5-year-old girl developed acute respiratory distress. On the fourth hospital day, both her legs became paralyzed except for slight muscle contraction in the right lower limb. Tendon reflexes in the lower limbs were diminished and there was a positive Babinski sign on the right. Sensation was normal in all modalities, and there was no uro-rectal disturbance. Spinal magnetic resonance imaging identified T2-hyperintense lesions with spinal cord edema, mainly involving the bilateral T11 to L1 anterior horns, with left side dominance extending to the left posterior horn. The neurological and neuro-radiological findings of our case were suggestive of HS; however, she had no history of bronchial asthma. An acetylcholine inhalation challenge eventually proved the presence of reversible airway hyper-responsiveness, allowing us to diagnose HS. We identified enterovirus D68 in the patient's intratracheal aspirates using a sensitive polymerase chain reaction assay. Intravenous immunoglobulin administrations at 2 g/kg<sup>2</sup> for 5 consecutive days were repeated every month up to four times. After these treatments, the muscle strength of her right lower limb slightly improved while her left lower leg remained completely paralyzed.

**Conclusion:** This case emphasizes the importance of provocation tests to reveal the presence of airway hyperresponsiveness when a child shows neurological signs mimicking HS following acute respiratory distress. Furthermore, the present case suggests a possible link between HS and acute flaccid paralysis following lower respiratory tract infection by enterovirus D68.

**Keywords:** Hopkins syndrome, Bronchial hyper-reactivity, Intravenous immunoglobulin, Enterovirus D68, First asthma attack

# Background

Hopkins syndrome (HS) is a poliomyelitis-like illness that occurs acutely after an asthmatic attack. It was first reported in 1974 [1], and so far only about 40 cases have been reported. HS mostly affects children, typically occurs within several days to a few weeks following an acute asthmatic attack, and presents as flaccid paralysis of one or more extremities. Due to its rarity, the pathogenesis

\* Correspondence: kira@neuro.med.kyushu-u.ac.jp

<sup>1</sup>Department of Neurology, Neurological Institute, Graduate School of Medical Sciences, Kyushu University, 3-1-1 Maidashi, Higashi-ku, Fukuoka 812-8582, Japan

Full list of author information is available at the end of the article



and effective therapy of HS remains to be elucidated. We report a case of HS occurring after a first episode of bronchial asthma (BA), associated with enterovirus D68 infection, in which the presence of airway hyper-responsiveness was confirmed by provocation tests.

# **Case presentation**

A healthy 5-year-old girl developed acute respiratory distress and became unconscious. On arrival at the Emergency Room, venous blood gas analysis showed type II respiratory failure and respiratory acidosis (pH 7.011, partial pressure of  $O_2$  93.7 mmHg, partial pressure of  $CO_2$  112.0 mmHg, serum bicarbonate concentration

© The Author(s). 2018 **Open Access** This article is distributed under the terms of the Creative Commons Attribution 4.0 International License (http://creativecommons.org/licenses/by/4.0/), which permits unrestricted use, distribution, and reproduction in any medium, provided you give appropriate credit to the original author(s) and the source, provide a link to the Creative Commons license, and indicate if changes were made. The Creative Commons Public Domain Dedication waiver (http://creativecommons.org/publicdomain/zero/1.0/) applies to the data made available in this article, unless otherwise stated. 27.0 mmol/l, base excess – 7.3 on room air). She was mechanically ventilated under midazolam sedation. Initially, anaphylactic shock of unknown origin was suspected. Epinephrine (0.03 mg/kg) was administered subcutaneously, leading to partial improvement in tidal volume. Serum immunoglobulin E (IgE) concentration was elevated (166 IU/ml, normal < 70 IU/ml for her age), and specific IgE to house dust mites was strongly positive (*Dermatophagoides pteronyssinus* 91.8 UA/ml; *Dermatophagoides farinae* > 100 UA/ml).

Although the patient had no history of BA, a first asthma attack was suspected, and methylprednisolone (2 mg/kg/day) and ampicillin/sulbactam (100 mg/kg/day) were given. Serologic tests for infection on the 2nd day after the onset of respiratory distress, including echovirus, enterovirus, coxsackievirus, poliovirus, herpes simplex virus, and Mycoplasma were negative. On the 4<sup>th</sup> day after symptom onset, she was weaned off mechanical ventilation and extubated. At this time, when her level of consciousness improved, her legs showed no paralysis. However, a few hours later when she woke from sleep, both her legs were paralyzed except for weak motor activity in the right anterior tibialis muscle. Patellar and Achilles tendon reflexes were diminished; there were no pathologic reflexes. Cerebrospinal fluid (CSF) analysis on the 21st day after symptom onset showed 7 cells/µl (100% mononuclear cells), elevated protein concentration (120 mg/dl, normal 15-40 mg/dl), and normal myelin basic protein concentration. Virus isolation culture did not detect any viruses in the CSF. Spinal magnetic resonance imaging (MRI) on the 21st day after symptom onset identified T2-hyperintense lesions with spinal cord edema, mainly involving the anterior horns bilaterally from T11 to L1, with left side dominance extending to the left posterior horn (Fig. 1). On the 23rd day after the onset, HS was suspected and intravenous immunoglobulin (IVIg) (400 mg/kg/day for 5 days) followed by intravenous methylprednisolone (30 mg/kg/day for 3 days) were administered, but there was no improvement over the next 3 weeks.

On the 47th day after symptom onset, she was transferred to our institution. She was alert and orientated, and her cranial nerves were intact. She had diffuse muscle atrophy in the left lower limb, with diminished tone but no fasciculation. Marked muscle weakness was evident in iliopsoas (Medical Research Council [MRC] scale grade right/left 0/0), the thigh adductors (0/0) and abductors (0/0), gluteus maximus (0/0), quadriceps femoris (0/0), biceps femoris (0/0), anterior tibialis (3/0), gastrocnemius (3/0), and dorsi- (3/0) and plantar-flexors of the toes (3/0). Tendon reflexes in the lower limbs were diminished. The Babinski sign was positive on the right. Sensation was normal in all modalities, and there was no uro-rectal disturbance. Complete blood count,

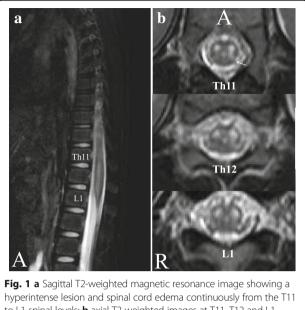

to L1 spinal levels; **b** axial T2-weighted images at T11, T12 and L1 show hyperintense lesions in both anterior horns, worse on the left, with left posterior horn involvement (arrow). Key: R, right; A, anterior

including eosinophil count, blood biochemistry, coagulation status, and the concentrations of D-dimer, proteins S and C and lupus anticoagulant were normal. Serum myeloperoxidase and proteinase-3 anti-neutrophil cytoplasmic antibodies were negative, and autoantibodies against aquaporin-4 and phospholipid-bound  $\beta$ 2–glycoprotein I were absent. Enterovirus D68 was detected in endotracheal aspirates (obtained on the 2nd day after symptom onset), but not in the CSF (obtained on the 21st day after onset), using a consensus-degenerate hybrid oligonucleotide primer polymerase chain reaction (PCR) method with direct sequencing,. Nerve conduction studies identified decreased compound muscle action potential amplitudes in the left tibial nerve (0.04 mV, normal > 2.9 mV). There was no evidence of arteriovenous malformation or arteriovenous fistula on spinal MR angiography. With parental permission, an acetylcholine (ACh) bronchial stimulation test was undertaken by a pulmonologist, which showed that inhalation of 5000 µg/ml ACh provoked wheezing and a rapid reduction in forced expiratory volume from 0.86 l/min to 0.50 l/min and a flow-volume loop typical of peripheral airway obstruction, both of which were reversed by 1.0 mg inhaled salbutamol. These findings were diagnostic of BA, and consequently HS.

Intravenous immunoglobulin 0.4 g/kg was administered for five consecutive days a month for 4 months, based on previous case reports showing its efficacy in HS [2, 3]. After treatment, power in the right anterior tibialis, dorsi- and plantar-flexors of the toes and gastrocnemius muscles improved to MRC grade 4, but power remained MRC grade 0 throughout the left lower limb. Spinal MRI undertaken on the 103rd day after symptom onset showed atrophy of the left anterior horn. She was transferred to another hospital for rehabilitation.

# **Discussion and conclusion**

In this patient, airway hypersensitivity provoked by ACh inhalation and reversed by a  $\beta$ -adrenoreceptor agonist together with atopy to *Dermatophagoides* suggests that her episode of acute respiratory distress was the first manifestation of BA [4]. Consequently, we judge her diagnosis to be HS following a first episode of BA associated with enterovirus D68 infection. Besides flaccid paraparesis due to lumbar anterior horn cell involvement, the patient had right pyramidal tract signs and left posterior horn involvement on MRI. Involvement of the pyramidal tracts and posterior horns have also been reported in HS [5, 6].

Although the pathogenesis of HS is not understood, infectious and immune mechanisms are thought to be responsible [2, 5, 7, 8]. We identified enterovirus D68 in our patient's intratracheal aspirates using a sensitive assay, even though serum anti-enterovirus antibodies were negative. Intriguingly, a series of cases of acute flaccid paralysis was reported after an outbreak of lower respiratory tract infection by enterovirus D68 in the USA in 2014 [9, 10]. In a nationwide survey undertaken in Japan in 2015, three out of 205 individuals diagnosed with enterovirus D68 infection exhibited flaccid paralysis (one of whom was our patient) (https://www.niid.go.jp/niid/ en/iasr-vol37-e/6283-inx432-e.html). Both our and the former cases [9, 10] are similar in that they showed severe paralysis and longitudinally extending spinal cord lesions of the central grey matter with predominant anterior horn involvement. However, the current case also had posterior horn involvement and no brainstem lesions, which distinguishes it from the cases with enterovirus D68 infection-related flaccid paralysis [9, 10]. Unfortunately, provocation tests to reveal the presence of airway hyper-responsiveness were not performed in any of the former cases with enterovirus D68 infection-related flaccid paralysis. Negative findings for enterovirus D68 in our patient's CSF do not support direct CNS invasion by the virus, but enterovirus D68 infection in the context of BA causing acute respiratory distress appears to have been the trigger for HS. The effectiveness of repeated IVIg in this case supports an immune-mediated mechanism for the pathogenesis of her flaccid myelitis, although the natural progression of the disease course is also a plausible explanation for her limited amelioration.

Alternatively, it is possible that the patient developed acute flaccid paralysis in the context of enterovirus D68 respiratory infection, which became particularly severe because she had asthma. Even in this case, we consider that IVIg administration is reasonable for treating acute flaccid paralysis caused by EVD68. IVIg contains neutralizing antibodies to EVD68 [11, 12] and has been shown to be effective in experimental animal infection by EVD68 [13] and in a patient with acute flaccid myelitis associated with EVD 68 infection [14]. Thus, the diagnosis of asthma is not pre-requisite for deciding the indication of immuno-therapy in the present, and similar, cases.

Given that a number of viruses can cause respiratory illness, to perform PCR targeting for enterovirus D68 in all patients with solely respiratory symptoms might not be acceptable to all clinicians. However, to detect enterovirus D68 prior to full development of paralysis is of great significance to avoid devastating sequelae, as seen in our patient and previously reported children with enterovirus D68 infection-related flaccid paralysis [9, 10]. Therefore, evaluating the presence of enterovirus D68 and strain differences [14] in both the CSF and intratracheal aspirates from patients with respiratory illness followed by paralysis is warranted in future to clarify any pathogenic roles. Additionally, development of more sensitive assays to detect enterovirus D68 in CSF may further illuminate the involvement of enterovirus D68 in HS.

## Abbreviations

ACh: Acetylcholine; BA: Bronchial asthma; CSF: Cerebrospinal fluid; HS: Hopkins syndrome; IgE: Immunoglobulin E; IVIg: Intravenous immunoglobulin; MRC: Medical Research Council; MRI: Magnetic resonance imaging; PCR: Primer polymerase chain reaction

# Acknowledgements

The authors thank Edanz Group Japan for the English language review.

#### Availability of data and materials

The datasets generated during the present study are available from the corresponding author upon reasonable request.

#### Authors' contributions

FH analyzed the data and drafted the manuscript; KY acquired clinical data and drafted the manuscript; SH, DM and RY conceptualized and revised the manuscript; JK drafted and revised the manuscript critically, and gave final approval of the version to be published. All authors read and approved the final manuscript.

# Ethics approval and consent to participate

Not applicable.

## Consent for publication

Written informed consent was obtained from the patient's parents for publication of this case report and any accompanying images. A copy of the written consent is available for review by the Editor of this journal.

#### **Competing interests**

The authors declare that they have no competing interests.

# **Publisher's Note**

Springer Nature remains neutral with regard to jurisdictional claims in published maps and institutional affiliations.

## Author details

<sup>1</sup>Department of Neurology, Neurological Institute, Graduate School of Medical Sciences, Kyushu University, 3-1-1 Maidashi, Higashi-ku, Fukuoka 812-8582, Japan. <sup>2</sup>Department of Pediatrics, Kure Medical center, Hiroshima, Japan.

# Received: 8 September 2017 Accepted: 14 May 2018 Published online: 23 May 2018

## References

- Hopkins IJ. Poliomyelitis-like illness associated with asthma in childhood. Lancet. 1974;1:760.
- Cantarín-Extremera V, González-Gutiérrez-Solana L, Ramírez-Orellana M, López-Marín L, Duat-Rodríguez A, Ruíz-Falcó-Rojas ML. Immune-mediated mechanisms in the pathogenesis of Hopkins syndrome. Pediatr Neurol. 2012;47:373–4. https://doi.org/10.1016/j.pediatrneurol.2012.08.006
- Cohen HA, Ashkenasi A, Ring H, Weiss R, Wolach B, Paret G, Barzilai A. Poliomyelitis-like syndrome following asthmatic attack (Hopkins' syndrome) –recovery associated with i.v. gamma globulin treatment. Infection. 1998;26: 247–9. http://www.ncbi.nlm.nih.gov/pubmed/9717685
- Arakawa H, Hamasaki Y, Kohno Y, Ebisawa M. Allergology international Japanese guidelines for childhood asthma 2017. Allergol Int. 2017;66:190–204. https://doi.org/10.1016/j.alit.2016.11.003
- Yeung SCM, Antonio G, Ip KS. Flaccid paralysis of the limbs after an asthmatic attack. Pediatr Neurol. 2010;42:133–6. https://doi.org/10.1016/j. pediatrneurol.2009.09.013
- Piero P, Longo MR, Scalia F, Polosa R, Kira JI, Falsaperla R. Recurrent Hopkin's syndrome: a case report and review of the literature. J Neurol Sci. 2010;297: 89–91. https://doi.org/10.1016/j.jns.2010.07.005
- Mizuno Y. Poliomyelitis-like illness after acute asthma (Hopkins syndrome)- a histological study of biopsied muscle in a case. Brain and Development. 1995;17:126–9.
- Manson JI. Immunological abnormalities in the syndrome of poliomyelitislike illness associated with acute bronchial asthma (Hopkins' syndrome). Arch Dis Child. 1980;55:26–32.
- Greninger AL, Naccache SN, Messacar K, Clayton A, Yu G, Somasekar S, Federman S, Stryke D, Anderson C, Yagi S, Messenger S, Wadford D, Xia D, Watt JP, Van Haren K, Dominguez SR, Glaser C, Aldrovandi G, Chiu CY. A novel outbreak enterovirus D68 strain associated with acute flaccid myelitis cases in the USA (2012-14): a retrospective cohort study. Lancet Infect Dis. 2015;15:671–82. https://doi.org/10.1016/S1473-3099(15)70093-9
- Messacar K, Schreiner TL, Maloney JA, Wallace A, Ludke J, Oberste MS, Nix WA, Robinson CC, Glodé MP, Abzug MJ, Dominguez SR. A cluster of acute flaccid paralysis and cranial nerve dysfunction temporally associated with an outbreak of enterovirus D68 in children in Colorado, USA. Lancet. 2015;385: 1662–71.
- Arora R, Kaplan M, Nelson M. Enterovirus-specific IgG in intravenous immunoglobulin preparations. J Clin Virol. 2015;106:172–5. https://doi.org/10.1016/S1473-3099(18)30094-X
- Zhang Y, Moore DD, Nix WA, Oberste MS, Weldon WC. Neutralization of enterovirus D68 isolated from the 2014 US outbreak by commercial intravenous immune globulin products. J Clin Virol. 2015;69:172–5. https://doi.org/10.1016/j.jcv.2015.06.086
- Hixon AM, Clarke P, Tyler KL. Evaluating treatment efficacy in a mouse model of enterovirus D68-associated paralytic myelitis. J Infect Dis. 2017;216: 1245–53.
- Esposito S, Chidini G, Cinnante C, Napolitano L, Giannini A, Terranova L. Acute flaccid myelitis associated with enterovirus-D68 infection in an otherwise healthy child. Virol J. 2017;14:1–5. https://doi.org/10.1186/s12985-016-0678-0

# Page 4 of 4

#### Ready to submit your research? Choose BMC and benefit from:

- fast, convenient online submission
- thorough peer review by experienced researchers in your field
- rapid publication on acceptance
- support for research data, including large and complex data types
- gold Open Access which fosters wider collaboration and increased citations
- maximum visibility for your research: over 100M website views per year

#### At BMC, research is always in progress.

Learn more biomedcentral.com/submissions

