https://doi.org/10.1186/s12883-018-1182-5

(2018) 18:177

Yang et al. BMC Neurology

Open Access



Neuromyelitis optica spectrum disorders with and without connective tissue disorders

Chun-Sheng Yang^{1*†}, Qiu Xia Zhang^{1†}, Sheng Hui Chang¹, Lin Jie Zhang¹, Li Min Li¹, Yuan Qi¹, Jing Wang¹, Zhi Hua Sun², Nannan Zhangning², Li Yang¹ and Fu-Dong Shi^{1,3}

Abstract

Background: Neuromyelitis optica spectrum disorders (NMOSD) often coexist with connective tissue disorders (CTD). The aim of this study was to investigate and compare the features of NMOSD with and without CTD.

Methods: NMOSD patients with (n = 18) and without CTD (n = 39) were enrolled, and the clinical, laboratory, and magnetic resonance imaging (MRI) features of the two groups were assessed.

Results: Most of the demographic and clinical features examined were similar between NMOSD patients with and without CTD. Serum immunoglobulin G (IgG), percentage of γ -globulin and seropositivity for several other autoantibodies were significantly elevated in NMOSD patients with CTD (P < 0.05). NMOSD with CTD was marked by longer spinal cord lesions and a lower frequency of short transverse myelitis (TM) than NMOSD without CTD (P < 0.05). NMOSD with CTD also featured more T1 hypointensity and T2 bright spotty lesions (BSLs) on MRI than NMOSD without CTD (P = 0.001 and 0.011, respectively). There were no other differences in laboratory, MRI and clinical characteristics between different NMOSD subtypes.

Conclusions: A few characteristics differed between NMOSD with and without CTD. NMOSD patients with CTD had higher serum IgG, longer spinal cord lesions, a lower frequency of short TM and more T1 hypointensity and T2 BSLs on spinal MRI than NMOSD patients without CTD.

Keywords: Neuromyelitis optica, Neuromyelitis optica spectrum disorders, Connective tissue disorders, Autoantibodies, Magnetic resonance imaging

Background

Neuromyelitis optica spectrum disorders (NMOSD) is a severe central nervous system (CNS) demyelinating syndrome, characterized by optic neuritis (ON) and acute myelitis [1]. Immunoglobulin G autoantibodies against aquaporin-4 (AQP4-IgG) play a key role in the pathogenesis and diagnosis of NMOSD. Standardized diagnostic criteria for NMOSD were published in 2015, further stratifying NMOSD based on serologic testing (NMOSD with or without AQP4-IgG). According to these criteria, NMOSD has six core clinical characteristics: ON, acute

[†]Chun-Sheng Yang and Qiu Xia Zhang contributed equally to this work. ¹Department of Neurology, Tianjin Neurological Institute, Tianjin Medical University General Hospital, No 154 Anshan Road, Heping District, Tianjin 300052, China

Full list of author information is available at the end of the article

myelitis, area postrema syndrome, acute brainstem syndrome, acute diencephalic clinical syndrome and symptomatic cerebral syndrome [2].

In addition to AQP4-IgG, antinuclear autoantibodies (ANAs) are also often detectable in patients with NMOSD who do not have clinical evidence of a systemic autoimmune disease [3]. However, an increasing number of reports have revealed that NMOSD often coexists with connective tissue disorders (CTD), particularly systemic lupus erythematosus (SLE) and Sjögren syndrome (SS) [3–5]. Whether there are clinically significant differences in NMOSD with and without CTD remains unclear. In this study, we investigated and compared the demographic, clinical, laboratory, and magnetic resonance imaging (MRI) characteristics of NMOSD with and without CTD.



© The Author(s). 2018 **Open Access** This article is distributed under the terms of the Creative Commons Attribution 4.0 International License (http://creativecommons.org/licenses/by/4.0/), which permits unrestricted use, distribution, and reproduction in any medium, provided you give appropriate credit to the original author(s) and the source, provide a link to the Creative Commons license, and indicate if changes were made. The Creative Commons Public Domain Dedication waiver (http://creativecommons.org/publicdomain/zero/1.0/) applies to the data made available in this article, unless otherwise stated.

^{*} Correspondence: cyang01@tmu.edu.cn

Methods

Patients

Through the hospital database, we reviewed the records of all NMOSD patients admitted to Tianjin Medical University General Hospital, Tianjin, China, from December 2014 to December 2017. The mean follow-up time was 5.27 (0.42-19) years. NMOSD was diagnosed according to the 2015 international consensus diagnostic criteria for NMOSD [2], and CTD was diagnosed by rheumatologists according to published criteria and typology guidelines (e.g., SLE [6], SS [7], rheumatoid arthritis (RA) [8], or undifferentiated CTD (UCTD) [9]). Other inclusion criteria were as follows: (a) the serum samples of all the patients were tested for AQP4-IgG, myelin oligodendrocyte glycoprotein immunoglobulin G (MOG-IgG), autoreactive antibodies ((ANAs), extractable nuclear antigen autoantibodies (ENAs), rheumatoid factor (RF), and anti-neutrophil cytoplasmic antibodies (ANCAs)), immunoglobulins, and complement (C); (b) spinal and brain MRI were available before high-dose intravenous methylprednisolone (IVMP) (1.0 g/ d for 3 days) or intravenous immunoglobulin G (IVIG) (0.4 g/kg.d for 5 days); and (c) the time between study inclusion and the last relapse was more than 3 months. We excluded MOG-IgG positive patients, since the pathophysiology of MOG-IgG associated NMOSD is probably different in comparison to AQP4-IgG positive NMOSD. The information of personal accounts and clinical signs, Kurtzke Expanded Disability Status Scale (EDSS) scores, blood and cerebrospinal fluid (CSF) laboratory data, and MRI were recorded in our databank. The EDSS was applied before high-dose IVMP or IVIG during relapse and during the remission period by two neurologists, both certified by Neurostatus for EDSS competency. The database comprised 74 Chinese patients diagnosed with NMOSD during the period. A total of 17 patients were excluded: 10 didn't have adequate data available, and another 7 were MOG-IgG positive. Ultimately, 39 NMOSD patients without CTD and 18 NMOSD patients with CTD were recruited in the cohort.

The study was approved by the Ethics Committee of Tianjin Medical University General Hospital, and written informed consent was obtained from each participant.

Laboratory testing

AQP4-IgG tests, MOG-IgG tests and CSF oligoclonal banding (OCB) were conducted in our clinical neuroimmunological laboratory. AQP4-IgG was detected by a cell-based assay (CBA), which has been described previously [10]. The plasmids were donated by Professor Angela Vincent and Professor David Beeson, Nuffield Department of Clinical Neurosciences, University of Oxford. Tests for autoreactive antibodies (ANAs, ENAs, RF and ANCAs), immunoglobulins, and complement were conducted, along with other serological profiling, in the immunology and clinical laboratory of our hospital.

MRI

MRI was performed using either a 1.5 T or a 3 T magnet from one of two manufacturers: GE (GE Medical Systems, Milwaukee, WI, USA) or Siemens (Siemens AG, Erlangen, Germany). Routine spinal MRI included T1-weighted imaging (T1WI), T2-weighted imaging (T2WI), a sagittal short tau inversion recovery (STIR) sequence, and T1WI with gadolinium enhancement. The T1 signal intensity of the lesion and the appearance of bright spotty lesions (BSLs) on T2 were recorded. 'T1 dark' was defined when the signal intensity of the lesion was similar to that of CSF on the T1WI. BSLs were defined when the signal intensity of the lesion approached that of the surrounding CSF without flow-void effects on the T2WI, as previously described [11, 12]. On axial T2WI, lesion distribution was classified as: 'peripherally- located' or 'centrally- located'. Lesions that were \geq 50% of the spinal cord area (transverse myelitis, TM) were noted. Short TM (<3 vertebral segments) was also recorded. The brain MRI protocol included diffusion-weighted images, T1WI, T2WI, fluid-attenuated inversion recovery (FLAIR) imaging, and contrast-enhanced T1WI. The slice thickness of the axial scans was 5 mm. MRI lesions were evaluated independently by two radiologists blinded to the patients' information.

Statistical analysis

Statistical analysis was performed using the Statistical Package for the Social Sciences (SPSS 22.0). All quantitative data in this study were presented as the mean \pm standard deviation (SD) or the median and range. We applied the Mann–Whitney U test for quantitative data and the chi-squared test or Fisher's exact test for qualitative data. The relationships between variables were analysed using Spearman's correlation coefficient and partial correlation analysis. *P*-values of < 0.05 were considered statistically significant.

Results

From 2014 to 2017, a total of 57 patients satisfied the diagnostic criteria for inclusion in this study: 39 NMOSD patients without CTD and 18 with CTD (including 7 with SS, 3 with SLE, 1 with RA, and 7 UCTD). The demographic and clinical features of NMOSD with CTD are summarized in Table 1. Among the 18 patients with CTD, 9 developed CTD before NMOSD (ranging from 2 months to 30 years), and in the other 9 patients, the diagnosis of CTD followed the diagnosis of NMOSD (ranging from 1 month to 5 years). The demographic and clinical features are summarized in Table 2. Regular therapy was defined as a full dose of

	SS(7)	UCTD (7)	SLE(3)	RA(1)
Gender, n (% female)	7 (100%)	7 (100%)	3 (100%)	1 (100%)
Age at onset, years	41.29 ± 11.73	39.29 ± 9.07	40.67 ± 11.15	45.0 ± 0
Follow-up duration, years	6.07 ± 4.44	5.54 ± 3.79	2.51 ± 1.96	2.0 ± 0
Annualized relapse rate (ARR)	1.87 ± 2.36	0.92 ± 0.51	1.40 ± 0.45	1.5 ± 0
neuropathic pain, <i>n</i> (%)	3 (30%)	6 (60%)	1 (10%)	0 (0%)
Number of attacks	5.29 ± 2.69	3.71 ± 1.70	3.67 ± 3.06	3.0 ± 0
EDSS at nadir	5.29 ± 2.84	4.21 ± 1.82	6.17 ± 2.36	3.0±0
EDSS at last follow-up	4.07 ± 2.99	2.21 ± 0.57	4.17 ± 2.47	2.0 ± 0
Initial presentation, <i>n</i> (%)				
ON	2 (28.57%)	2 (28.57%)	1 (33.33%)	1 (100%)
Area postrema syndrome	2 (28.57%)	0 (0%)	0 (0%)	0 (0%)
AM	2 (28.57%)	5 (71.43%)	2 (66.67%)	0 (0%)
Others	1 (14.29%)	0 (0%)	0 (0%)	0 (0%)

Table 1 Demographic and clinical characteristics of NMOSD with CTD

Abbreviations: NMOSD neuromyelitis optica spectrum disorders, CTD connective tissue disorders, SS Sjögren syndrome, UCTD undifferentiated connective tissue disorders, SLE systemic lupus erythematosus, RA rheumatoid arthritis, EDSS Kurtzke Expanded Disability Status Scale, ON optica neuritis, AM acute myelitis

Table 2 Demographic and clinical characteristics of NMOSD with and without CTD

	NMOSD (39)	NMOSD with CTD (18)	Р
Gender, n (% female)	37 (94.9%)	18 (100%)	0.839
Age at onset, years	39.97 ± 13.82	42.33 ± 11.29	0.530
Follow-up duration, years	5.63 ± 4.63	5.04 ± 3.83	0.641
Annualized relapse rate (ARR)	0.98 ± 0.54	1.40 ± 1.51	0.127
ARR before regular medication	1.58 ± 2.18	1.66 ± 1.44	0.899
ARR after regular medication	0.64 ± 0.79	1.39 ± 1.96	0.100
Number of attacks	3.97 ± 2.07	4.28 ± 2.32	0.623
Neuropathic pain, n (%)	21 (53.8%)	10 (55.6%)	0.904
EDSS at nadir	3.5 (1, 8)	4 (1.5, 8.5)	0.031*
Visual functions	0 (0, 6)	1 (0, 6)	0.139
Pyramidal functions	1 (0, 4)	2 (0, 4)	0.219
Sensory functions	2 (0, 4)	3 (0, 4)	0.007*
Bowel and bladder	0 (0, 5)	3 (0, 5)	0.256
EDSS at last follow-up	2 (1, 8)	2.5 (1.5, 8.5)	0.403
Visual functions	0 (0, 4)	1 (0, 6)	0.111
Pyramidal functions	1 (0, 4)	1 (0, 4)	0.595
Sensory functions	1 (0, 4)	2 (0, 4)	0.063
Bowel and bladder	0 (0, 5)	0 (0, 5)	0.856
Initial presentation, n (%)			
ON	14 (35.9%)	6 (33.3%)	0.850
Area postrema syndrome	8 (20.5%)	2 (11.1%)	0.622
AM	15 (38.5%)	9 (50.0%)	0.412
Others	2 (5.1%)	1 (5.6%)	1.000

Abbreviations: NMOSD neuromyelitis optica spectrum disorders, CTD connective tissue disorders, EDSS Kurtzke Expanded Disability Status Scale, ON optica neuritis, AM acute myelitis *P < 0.05

immunosuppressants. NMOSD patients with CTD had higher EDSS scores and more severe sensory disability at nadir than NMOSD patients without CTD (P < 0.05). No other significant demographic or clinical features difference

was found in between NMOSD patients with and without CTD (P > 0.05).

The laboratory features of the patients are summarized in Table 3. CSF white blood cell (WBC) counts, protein,

Table 3 Laboratory features between NMOSD with and without CTD

	NMOSD (39)	NMOSD with CTD (18)	Р
CSF Index			
Elevated white cell count (> 8 × 10 ⁶ /L), n (%)	5 (12.8%)	5 (27.8%)	0.315
Elevated protein (> 0.4 g/L), n (%)	12 (30.8%)	5 (27.8%)	0.819
OCB, <i>n</i> (%)	1 (2.6%)	1 (5.6%)	1.000
Glu (2.5–4.4 mmol/L)	3.69 ± 1.00	3.19 ± 1.30	0.137
Cl (119-130 mmol/L)	127.25 ± 5.32	126.29 ± 5.41	0.585
Serums Index			
AQP4-Ab, n (%)	29 (74.4%)	12 (66.7%)	0.548
lgG (751–1560 mg/dl)	1161.73 ± 393.18	1696.06 ± 760.54	0.013*
lgA (82-453 mg/dl)	220.90 ± 95.81	372.66 ± 290.69	0.051
lgM (46–304 mg/dl)	114.47 ± 64.61	89.41 ± 35.85	0.144
C3 (79–152 mg/dl)	104.64 ± 67.35	99.29 ± 17.12	0.750
C4 (16–38 mg/dl)	23.20 ± 16.12	22.24 ± 9.92	0.822
CRP (> 0.8 mg/dl), n (%)	4 (10.3%)	6 (33.3%)	0.079
lgE (> 165 IU/ml), n (%)	2 (5.1%)	1 (5.6%)	1.000
ANA (> 1:80), n (%)	22 (56.4%)	17 (94.4%)	0.004*
Anti-dsDNA, n (%)	1 (2.6%)	1 (5.6%)	1.000
Anti-nRNP, <i>n</i> (%)	0 (0.0%)	1 (5.6%)	-
Anti-Sm, <i>n</i> (%)	0 (0.0%)	1 (5.6%)	-
Anti-SSA, n (%)	10 (25.6%)	15 (83.3%)	< 0.001
Anti-Ro52, n (%)	9 (23.1%)	13 (72.2%)	< 0.001
Anti-SSB, <i>n</i> (%)	2 (5.1%)	8 (44.4%)	0.001*
Anti-Scl70, n (%)	0 (0.0%)	0 (0.0%)	=
Anti-Jo1, <i>n</i> (%)	0 (0.0%)	0 (0.0%)	-
ACA, n (%)	0 (0.0%)	0 (0.0%)	-
AnuA, <i>n</i> (%)	0 (0.0%)	3 (16.7%)	-
AHA, n (%)	2 (5.1%)	2 (11.1%)	0.792
ARPA, n (%)	0 (0.0%)	0 (0.0%)	-
GPI (> 0.20 mg/L), <i>n</i> (%)	2 (5.1%)	1 (5.6%)	1.000
RF (> 20 IU/ml), n (%)	3 (7.7%)	7 (38.9%)	0.012*
ASO (> 116 IU/ml), n (%)	4 (10.3%)	3 (16.7%)	0.802
globulin (53.8–68.2)	66.91 ± 3.43	63.07 ± 6.61	0.032*
a1 globulin (1.1–3.7%)	2.17 ± 0.52	2.46 ± 1.45	0.328
α2 globulin (8.5–14.5%)	9.05 ± 1.35	8.97 ± 1.40	0.843
βglobulin (8.6–14.8%)	8.92 ± 1.51	8.97 ± 2.22	0.926
γglobulin (9.2–18.2%)	12.95 ± 3.13	16.87 ± 6.35	0.023*

Abbreviations: NMOSD neuromyelitis optica spectrum disorders, CTD connective tissue disorders, CSF cereberal spinal fluid, OCB oligoclonal bands, Glu glucose, Cl chloride, C complements, CRP C-reactive protein, ANA antinuclear antibodies, Anti-dsDNA anti-double stranded DNA antibodies, Anti-nRNP antinuclear ribonucleoprotein, Anti-Sm anti-Sm antibodies, Anti-SSA/Ro52/SSB anti-SSA/Ro52/SSB antibodies, Anti-Scl70 anti-topoisomerase I antibodies, Anti-Jo1 anti-Jo1 antibodies, ACA anti-neutrophil cytoplasmic antibodies, Anua anti-nucleosome antibody, AHA anti-histone antibody, ARPA anti-ribonucleoprotein antibodies, GPI Glucose-6 phosphate isomerase, RF rheumatoid factor, ASO Anti-streptolysin **P < 0.001, *P < 0.05 and chloride (Cl) showed no significant difference between the two groups. The level of serum IgG was significantly higher in NMOSD patients with CTD than those without CTD (P = 0.013), and a similar result was found for the percentage of γ -globulin (P = 0.023). Furthermore, ANA, anti-SSA/Ro antibodies (anti-SSA), anti-SSB/La antibodies (anti-SSB), anti-Ro52, and RF were significantly higher in NMOSD patients with CTD than in those without CTD (P < 0.05). However, there was no difference between the two groups in the positivity rate of AQP4-IgG, OCB, CRP (C-reactive protein), IgE, anti-dsDNA (anti-double stranded DNA antibodies), anti-nRNP (antinuclear ribonucleoprotein), anti-Sm (anti-Sm antibodies), anti-Scl70 (anti-topoisomerase I antibodies), anti-Jo1 (anti-Jo-1 antibodies), ACA (anti-neutrophil cytoplasmic antibodies), AnuA (anti-nucleosome antibody), AHA (anti-histone antibody), ARPA (anti-ribonucleoprotein antibodies), or GPI (Glucose-6 phosphate isomerase). No significant difference was found in the level of IgA, IgM, C3, or C4 between the two groups of patients.

The spinal and brain MRI features of the patients are summarized in Tables 4 and 5, respectively. Representative MRI abnormalities (arrows) in NMOSD patients with CTD are shown in Fig. 1. The length of spinal cord lesions was longer in NMOSD patients with CTD than in NMOSD patients without CTD (P = 0.018). There was no significant difference in the frequency of short TM at onset between the two groups. However, the frequency of short TM at the initial manifestation of myelitis was significantly higher in NMOSD patients without CTD than in those with CTD (P = 0.010). The frequency of T1 hypointensity and T2 BSLs in acute myelitis was higher in NMOSD patients with CTD than in those without CTD (P = 0.001 and 0.011, respectively). No significant difference between the two groups was observed in any of the other MRI features.

Pearson correlation results showed that EDSS scores were positively correlated with group classification (NMOSD with or without CTD) (r = 0.286, P = 0.031), the length of spinal cord lesions (r = 0.488, P < 0.001) and T1 hypointensity (r = 0.362, P = 0.006). EDSS scores showed no correlation with T2 BSLs (r = 0.172, P = 0.202) or AQP4-IgG positivity status (r = -0.117, P = 0.388). However, partial correlation results showed that EDSS scores had no correlation with group classification after control-ling for lesion length and T1 hypointensity (r = 0.003, P = 0.985).

Discussion

In the present study, we found that patients with NMOSD and CTD were similar to those without CTD in all tested demographic and clinical features except EDSS scores, especially sensory disability at nadir. Furthermore, most

 Table 4
 Spinal MRI features between NMOSD with and without

 CTD

	NMOSD (39)	NMOSD with CTD (18)	Р
Sagittal location			
length of lesions (VB)	4.44 ± 2.89	7.56 ± 4.79	0.018*
Short TM at onset, <i>n</i> (%)	7 (17.9%)	1 (5.6%)	0.400
Initial short TM, n (%)	18 (46.2%)	2 (11.1%)	0.010*
Location of spinal lesions, n (%)		
Cervical cord	13 (33.3%)	2 (11.1%)	0.148
Cervico-thoracic cord	16 (41.0%)	10 (55.6%)	0.306
Thoracic cord	10 (25.6%)	6 (33.3%)	0.548
Axial location, n (%)			
Centrally located	38 (97.4%)	18 (100.0%)	1.000
Peripherally located	1 (2.6%)	0 (0.0%)	1.000
enhancement	11 (28.2%)	8 (44.4%)	0.227
Acute phase			
T1 dark, <i>n</i> (%)	17 (43.6%)	16 (88.9%)	0.001*
T2 BSLs, n (%)	14 (35.9%)	13 (72.2%)	0.011*
Chronic phase			
Fragmentation, <i>n</i> (%) or 'bead-like' lesions	25 (64.1%)	8 (44.4%)	0.162
Disappearance, n (%)	9 (23.1%)	7 (38.9%)	0.217
Atrophy, <i>n</i> (%)	5 (12.8%)	3 (16.7%)	1.000

Abbreviations: NMOSD neuromyelitis optica spectrum disorders, CTD connective tissue disorders, VB vertebral segments, TM transverse myelitis, BSLs bright spotty lesion

*P < 0.05

clinical, laboratory, and MRI features also did not show significant differences between the two groups. However, a number of autoantibodies, CSF indexes, and MRI features differed significantly.

NMOSD patients with CTD had increased amounts of T1 hypointensity and T2 BSLs on spinal MRI in

Table 5 Brain MRI features at onset between NMOSD with and without CTD

Michout CID			
	NMOSD (39)	NMOSD with CTD (18)	Р
Brain lesions, n (%)	14 (35.9%)	9 (50.0%)	0.313
Brain lobes	5 (12.8%)	5 (27.8%)	0.315
Basal ganglia	0 (0)	3 (16.7%)	-
Hypothalamic and thalamic	1 (2.6%)	0 (0)	-
Callosum	0 (0)	1 (5.6%)	-
Midbrain	1 (2.6%)	1 (5.6%)	1.000
Pons	1 (2.6%)	0 (0)	-
Medulla oblongata	8 (20.5%)	2 (11.1%)	0.622
Area postrema	8 (20.5%)	2 (11.1%)	0.622

Abbreviations: NMOSD neuromyelitis optica spectrum disorders, CTD connective tissue disorders

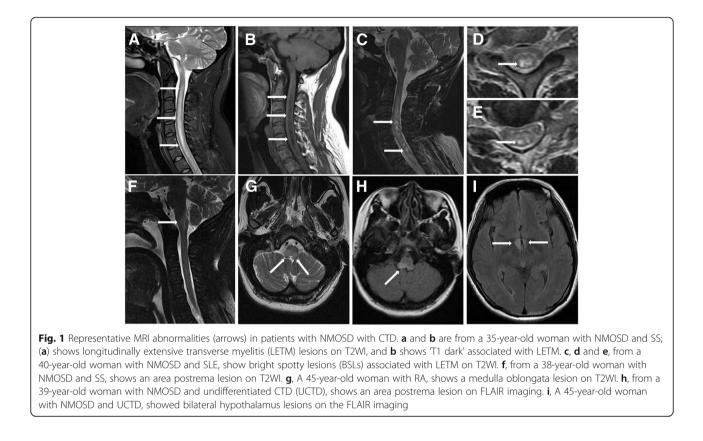

acute myelitis. T1 hypointensity and T2 BSLs probably indicated intense damage of the spinal cord [11, 12]. However, the characteristics of spinal MRI did not show any significant difference between the two groups in the chronic phase. These findings may partially explain the differences in sensory disability and EDSS scores at nadir. Since CTDs can cause peripheral neuropathy leading to sensory deficits, electromyography should be performed to exclude that diagnosis. None of the patients in the present study showed clinical symptoms or signs caused by peripheral neuropathy until the last follow-up, according to their records. Pain is common in NMOSD and can lead to a reduced quality of life [13, 14]. In the present study, neuropathic pain (NP) was defined carefully according to previous reports [13, 15]. Almost half of the patients in both groups complained of NP in the present study, the characteristics and intensity of this pain should be evaluated in the future using previously reported methods [13].

The serum autoantibody AQP4-IgG is highly sensitive and specific for NMOSD [16]. In 2004, Lennon and colleagues reported this autoantibody as a frequent feature of NMOSD; the presence of the antibody was 73% sensitive and 91% specific for clinically defined neuromyelitis optica (NMO) [17]. Since then, many study groups have tested AQP4-IgG in patients with NMO or NMOSD, with the reported frequency varying according to the assay, e.g., immunofluorescence, immunoprecipitation, radioimmunoprecipitation or CBA [18–22]. The new diagnostic criteria for NMOSD recommended CBA for the detection of AQP4-IgG because of its good sensitivity and specificity. Hence, we adopted CBA to detect AQP4-IgG in the present study. The seroprevalence of AQP4-IgG was 74.4% and 66.7% in patients with and without CTD, respectively, with no significant difference. This result was similar to those of Jarius et al. [23], who found that AQP4-IgG seropositivity in patients with CTD and co-existing neurological disorders was restricted to those with NMOSD [23]. This finding strongly suggests that AQP4-IgG was linked to the pathogenesis of NMOSD in those patients.

Although the frequency of ANAs was significantly higher in NMOSD patients with CTD than in those without CTD in our study, the frequency of ANAs in the latter group was more than 50%, which was similar to the frequencies reported in other reports [5, 11, 23–26]. Until now, the exact relationship between NMOSD and CTD has been unknown. A prevailing notion of NMOSD pathogenesis is that it is a complication of CTD manifested predominantly in the CNS. If a complication of CTD were the cause of NMOSD, one would expect that CTD would consistently be diagnosed before the onset of NMOSD. However, of the 18 NMOSD patients with CTD in our study, only 9 developed CTD before NMOSD, and in the other 9, the diagnosis of CTD followed the diagnosis of NMOSD, which was similar to previously reported data [5]. This chronology may support the current hypothesis that NMOSD and CTD can be co-existing conditions that are clinically expressed in patients susceptible to autoimmunity [27]. In the present study, the level of serum IgG and the percentage of y-globulin were significantly higher in patients with CTD than in those without CTD, which was in agreement with a previous study [28]. Zhang and co-workers also found higher levels of CRP in NMOSD patients with autoimmune diseases than in those without autoimmune diseases. These findings may suggest that NMOSD patients with CTD have an intensified autoimmune response.

Longitudinally extensive transverse myelitis (LETM) lesions on spinal cord MRI are regarded as one of the six core clinical characteristics of NMOSD. The spinal cord lesions of NMOSD patients with CTD were longer than those of NMOSD patients without CTD. An increased frequency of both 'T1 dark' and T2 BSLs was found in NMOSD patients with CTD compared to those without CTD, in contrast to the findings of another study [28]. As previously reported, 'T1 dark' signals on spinal MRI was relatively specific to NMOSD, and were rarely found in MS [11, 12]. This feature may indicates early necrosis and cavity formation caused by intense cord damage. In previous reports, BSLs on axial T2WI were the most distinctive finding of NMO on spinal MRI, with frequencies of 54% and 86.1%, respectively [11, 12]. The pathophysiology of BSLs remains unclear. Compared to BSL-negative patients, BSL-positive patients had a higher frequency of contrast-enhanced lesions. Hence BSLs probably reflect severe damage to the spinal cord, which may destroy the blood-brain barrier (BBB) [11]. These significant differences between the two groups may also indicate that NMOSD patients with CTD are prone to intense autoimmune responses, which is in accordance with the elevated IgG, increased EDSS scores at nadir and intensified sensory disability in these patients compared to those without CTD. CTD-induced tissue damage probably promotes AQP4-IgG-induced pathology. ANAs or other inflammatory mechanisms in CTD may contribute to vascular damage and disruption of the BBB induced by vasculitis, which makes the AQP4-IgG accessible to the CNS and triggers the AQP4-IgG-mediated inflammatory cascade [23, 27]. EDSS scores were positively correlated with group classification (NMOSD and NMOSD with CTD), the length of spinal cord lesions and T1 hypointensity. However, partial correlation results showed that EDSS had no correlation with different groups after adjusting for the length of spinal cord lesions and T1 hypointensity. Therefore, the elevated EDSS scores in NMOSD patients with CTD may be due to the increased length of spinal cord lesions and frequency of T1 hypointensity. The results may also be influenced by other factors, which we will explore and investigate in the future.

Short TM (<3 vertebral segments) is considered non-characteristic of NMOSD. In our study, we found that short TM is not uncommon in NMOSD. A short TM episode as an onset symptom was found in 17.9% of NMOSD patients without CTD and 5.6% of those with CTD, which were higher than those published in a previous report [29]. This difference was probably because Flanagan's study included only AQP4-IgG-positive NMOSD cases. The frequency of short TM at the initial manifestation of myelitis was lower in NMOSD patients with CTD than in those without CTD, which may also indicate that NMOSD patients with CTD have a more intense autoimmune response. This finding is also consistent with the elevated levels of IgG and EDSS at nadir in NMOSD patients with CTD. Short TM can be the first presentation of NMOSD, which may delay diagnosis and treatment. Therefore, short TM, especially complicated with 'T1 dark' and/or T2 BSLs, should not exclude consideration of AQP4-IgG and ANAs testing, which may be helpful for avoiding delayed diagnosis and treatment of NMOSD.

Brain MRI in NMOSD is historically thought to be normal or non-specific, especially at the onset of the disease. However, the presence of certain lesions described as specific to NMOSD may be helpful in its diagnosis. Classic NMOSD lesions are those located at sites of high AQP4 expression, such as the periependymal areas, which include the hypothalamus, periaqueductal grey and area postrema [30]. Brain lesions are present in approximately half of patients at presentation [30, 31], and increase in number with disease progression [30, 32]. We investigated brain MRI findings at onset in all patients in the study. The frequency of abnormal brain MRI findings was 35.9% in NMOSD patients without CTD and 50% in those with CTD; these rates were not significantly different. Nearly all of the supratentorial lesions were non-specific and asymptomatic. These lesions were dot-like or patchy, < 3 cm in diameter, and located in the cerebral deep white matter, as previously described [33]. Infratentorial lesions were more common and specific than supratentorial lesions. In our study, patients had a higher frequency of medulla oblongata lesions than pons or midbrain lesions. This result was consistent with previous reports [28, 34–37]. Although the medulla was the most common brainstem lesion location in NMO, only a few patients showed MRI lesions in the area postrema at onset in our study, which was consistent with the findings of our previous study [10], and all but one of the patients were free of apparent hypothalamic lesions at

onset. 'Classic-' or 'typical NMO lesions' located at the hypothalamus and area postrema are highly specific to the diagnosis of NMOSD; however, these lesions are seen in only a minority of patients, especially at onset [30, 38, 39].

This study had certain limitations. First, as this study is retrospective, bias is inevitable. Second, all the patients came from a single centre, and were insufficient in number. In the future, we will recruit more NMOSD patients with and without CTD and test the titer of AQP4-IgG, which may lead to a deeper understanding of the significance of CTD in NMOSD.

Conclusions

In conclusion, NMOSD patients with and without CTD were similar in most of the demographic, clinical and laboratory features that we examined. NMOSD patients with CTD have more frequent of T1 hypointensity and T2 BSLs, longer spinal cord lesions on MRI and a lower frequency of short TM than those without CTD.

Abbreviations

ACA: Anti-neutrophil cytoplasmic antibodies; AHA: Anti-histone antibody; AM: Acute myelitis; ANAs: Antinuclear autoantibodies; ANCAs: Anti-neutrophil cytoplasmic antibodies; anti-dsDNA: Anti-double stranded DNA antibodies; anti-Jo1: Anti-Jo-1 antibodies; anti-nRNP: Antinuclear ribonucleoprotein; anti-Scl70: Anti-topoisomerase I antibodies; anti-Sm: Anti-Sm antibodies; anti-SSA: Anti-SSA/Ro antibodies; anti-SSB: Anti-SSB/La antibodies; AnuA: Anti-nucleosome antibody; AQP4-IgG: Immunoglobulin G autoantibodies against aquaporin-4; ARPA: Anti-ribonucleoprotein antibodies; ASO: Anti-streptolysin; BBB: Blood-brain barrier; BSLs: Bright spotty lesions; C: Complement; CBA: Cell-based assay; CI: Chloride; CNS: Central nervous system; CRP: C-reactive protein; CSF: Cerebrospinal fluid; CTD: Connective tissue disorders; EDSS: Kurtzke Expanded Disability Status Scale; ENAs: Extractable nuclear antigen autoantibodies; FLAIR: Fluid-attenuated inversion recovery; Glu: Glucose; GPI: Glucose-6 phosphate isomerase; IgG: Immunoglobulin G; IVIG: Intravenous immunoglobulin G; IVMP: Intravenous methylprednisolone; LETM: Longitudinally extensive transverse myelitis; MOG-lgG: Myelin oligodendrocyte glycoprotein immunoglobulin G; MRI: Magnetic resonance imaging; NMO: Neuromyelitis optica; NMOSD: Neuromyelitis optica spectrum disorders; NP: Neuropathic pain; OCB: Oligoclonal banding; ON: Optic neuritis; RA: Rheumatoid arthritis; RF: Rheumatoid factor; SD: Standard deviation; SLE: Systemic lupus erythematosus; SPSS: Statistical Package for the Social Sciences; SS: Sjögren syndrome; STIR: Sagittal short tau inversion recovery; T1WI: T1-weighted imaging; T2WI: T2-weighted imaging; TM: Transverse myelitis; UCTD: Undifferentiated connective tissue disorders; VB: Vertebral segments; WBC: White blood cell

Acknowledgements

We thank Drs A. Vincent and D. Beeson for providing plasmids for AQP4, and we thank our patients for participating in this study.

Funding

The study was supported by the National Natural Science Foundation of China (grant number: 81571172) and the Tianjin Research Program of Application Foundation and Advanced Technology (grant number: 15JCYBJC49800).

Availability of data and materials

The datasets used and/or analysed during the current study are available from the corresponding author on reasonable request.

Authors' contributions

CSY, LY and FDS participated in study design. CSY, QXZ, SHC, LJZ, LML, YQ and JW participated in data collection. ZHS and NNZN participated in MRI analysis. CSY and QXZ participated in statistical analysis. All authors read and approved the final manuscript.

Ethics approval and consent to participate

The study was approved by the Ethics Committee of Tianjin Medical University General Hospital, and written informed consent was obtained from each participant. This study was performed in accordance with the Declaration of Helsinki and all authors agreed the publish statements of BMC Neurology.

Consent for publication

Written informed consent for publication of their clinical details and clinical images was obtained from all the patients. A copy of the consent form is available for review by the Editor of this journal.

Competing interests

The authors declare that they have no competing interests.

Publisher's Note

Springer Nature remains neutral with regard to jurisdictional claims in published maps and institutional affiliations.

Author details

¹Department of Neurology, Tianjin Neurological Institute, Tianjin Medical University General Hospital, No 154 Anshan Road, Heping District, Tianjin 300052, China. ²Department of Radiology, Tianjin Medical University General Hospital, No 154 Anshan Road, Heping District, Tianjin 300052, China. ³Department of Neurology, Barrow Neurological Institute, St. Joseph's Hospital and Medical Center, Phoenix, AZ 85013, USA.

Received: 3 July 2018 Accepted: 18 October 2018 Published online: 24 October 2018

References

- Wingerchuk DM, Lennon VA, Pittock SJ, Lucchinetti CF, Weinshenker BG. Revised diagnostic criteria for neuromyelitis optica. Neurology. 2006;66:1485–9.
- Wingerchuk DM, Banwell B, Bennett JL, et al. International consensus diagnostic criteria for neuromyelitis optica spectrum disorders. Neurology. 2015;85:177–89.
- Wingerchuk DM, Lennon VA, Lucchinetti CF, Pittock SJ, Weinshenker BG. The spectrum of neuromyelitis optica. Lancet Neurol. 2007;6:805–15.
- Wang Y, Wu A, Chen X, et al. Comparison of clinical characteristics between neuromyelitis optica spectrum disorders with and without spinal cord atrophy. BMC Neurol. 2014;14:246.
- Pittock SJ, Lennon VA, de Seze J, et al. Neuromyelitis optica and non organspecific autoimmunity. Arch Neurol. 2008;65:78–83.
- Petri M, Orbai AM, Alarcón GS, et al. Derivation and validation of the systemic lupus international collaborating clinics classification criteria for systemic lupus erythematosus. Arthritis Rheum. 2012;64:2677–86.
- Shiboski SC, Shiboski CH, Criswell L, et al. American College of Rheumatology classification criteria for Sjögren's syndrome: a data-driven, expert consensus approach in the Sjögren's international collaborative clinical Alliance cohort. Arthritis Care Res (Hoboken). 2012;64:475–87.
- Aletaha D, Neogi T, Silman AJ, et al. 2010 rheumatoid arthritis classification criteria: an American College of Rheumatology/European league against rheumatism collaborative initiative. Arthritis Rheum. 2010;62:2569–81.
- Mosca M, Tani C, Vagnani S, Carli L, Bombardieri S. The diagnosis and classification of undifferentiated connective tissue diseases. J Autoimmun. 2014;48–49:50–2.
- 10. Yang C-S, Zhang D-Q, Wang J-H, et al. Clinical features and sera antiaquaporin 4 antibody positivity in patients with demyelinating disorders of the central nervous system from Tianjin, China. CNS Neurosci Ther. 2014;20:32–9.
- Yonezu T, Ito S, Mori M, Babb J, Loh J, Shepherd TM. 'Bright spotty lesions' on spinal magnetic resonance imaging differentiate neuromyelitis optica from multiple sclerosis. Mult Scler. 2014;20:331–7.

- Pekcevik Y, Mitchell CH, Mealy MA, et al. Differentiating neuromyelitis optica from other causes of longitudinally extensive transverse myelitis on spinal magnetic resonance imaging. Mult Scler. 2016;22:302–11.
- Pellkofer HL, Havla J, Hauer D, et al. The major brain endocannabinoid 2-AG controls neuropathic pain and mechanical hyperalgesia in patients with neuromyelitis optica. PLoS One. 2013;9(8):e71500. https://doi.org/10.1371/ journal.pone.0071500 eCollection 2013.
- Kanamori Y, Nakashima I, Takai Y, et al. Pain in neuromyelitis optica and its effect on quality of life: a cross-sectional study. Neurology. 2011;77:652–8.
- Bouhassira D, Attal N, Alchaar H, et al. Comparison of pain syndromes associated with nervous or somatic lesions and development of a new neuropathic pain diagnostic questionnaire (DN4). Pain. 2005;114:29–36.
- Lennon VA, Kryzer TJ, Pittock SJ, Verkman AS, Hinson SR. IgG marker of optic-spinal multiple sclerosis binds to the aquaporin-4 water channel. J Exp Med. 2005;202:473–7.
- 17. Lennon VA, Wingerchuk DM, Kryzer TJ, et al. A serum autoantibody marker of neuromyelitis optica: distinction from multiple sclerosis. Lancet. 2004;364:2106–12.
- Marignier R, De Seze J, Durand-Dubief F, et al. NMO-IgG and Devic's neuromyelitis optica: a French experience. Mult Scler. 2008;14:440–5.
- 19. Jarius S, Franciotta D, Bergamaschi R, et al. NMO-IgG in the diagnosis of neuromyelitis optica. Neurology. 2007;68:1076–7.
- Takahashi T, Fujihara K, Nakashima I, et al. Antiaquaporin-4 antibody is involved in the pathogenesis of NMO: a study on antibody titre. Brain. 2007;130:1235–43.
- Waters P, Jarius S, Littleton E, et al. Aquaporin-4 antibodies in neuromyelitis optica and longitudinally-extensive transverse myelitis. Arch Neurol. 2007;65:913–9.
- 22. Paul F, Jarius S, Aktas O, et al. Antibody to aquaporin 4 in the diagnosis of neuromyelitis optica. PLoS Med. 2007;4:e133.
- Jarius S, Jacobi C, de Seze J, et al. Frequency and syndrome specificity of antibodies to aquaporin-4 in neurological patients with rheumatic disorders. Mult Scler. 2011;17:1067–73.
- de Seze J, Stojkovic T, Ferriby D, et al. Devic's neuromyelitis optica: clinical, laboratory, MRI and outcome profile. J Neurol Sci. 2002;197:57–61.
- Jacob A, McKeon A, Nakashima I, et al. Current concept of neuromyelitis optica (NMO) and NMO spectrum disorders. J Neurol Neurosurg Psychiatry. 2013;84:922–30.
- Hummers LK, Krishnan C, Casciola-Rosen L, et al. Recurrent transverse myelitis associates with anti-Ro (SSA) autoantibodies. Neurology. 2004; 62:147–9.
- 27. Wingerchuk DM, Weinshenker BG. The emerging relationship between neuromyelitis optica and systemic rheumatologic autoimmune disease. Mult Scler. 2012;18:5–10.
- 28. Zhang B, Zhong Y, Wang Y, et al. Neuromyelitis optica spectrum disorders without and with autoimmune diseases. BMC Neurol. 2014;14:162.
- Flanagan EP, Weinshenker BG, Krecke KN, et al. Short myelitis lesions in aquaporin-4-IgG-positive neuromyelitis optica spectrum disorders. JAMA Neurol. 2015;72:81–7.
- Pittock SJ, Lennon VA, Krecke K, Wingerchuk DM, Lucchinetti CF, Weinshenker BG. Brain abnormalities in neuromyelitis optica. Arch Neurol. 2006;63:390–6.
- Kıyat-Atamer A, Ekizoğlu E, Tüzün E, et al. Long-term MRI findings in neuromyelitis optica: seropositive versus seronegative patients. Eur J Neurol. 2013;20:781–7.
- 32. Cabrera-Gomez JA, Kister I. Conventional brain MRI in neuromyelitis optica. Eur J Neurol. 2012;19:812–9.
- Kim W, Park MS, Lee SH, et al. Characteristic brain magnetic resonance imaging abnormalities in central nervous system aquaporin-4 autoimmunity. Mult Scler. 2010;16:1229–36.
- Lu Z, Zhang B, Qiu W, et al. Comparative brain stem lesions on MRI of acute disseminated encephalomyelitis, neuromyelitis optica, and multiple sclerosis. PLoS One. 2011;6:e22766.
- Downer JJ, Leite MI, Carter R, Palace J, Küker W, Quaghebeur G. Diagnosis of neuromyelitis optica (NMO) spectrum disorders: is MRI obsolete? Neuroradiology. 2012;54:279–85.
- Asgari N, Skejoe HPB, Lillevang ST, Steenstrup T, Stenager E, Kyvik KO. Modifications of longitudinally extensive transverse myelitis and brainstem lesions in the course of neuromyelitis optica (NMO): a population-based, descriptive study. BMC Neurol. 2013;13:33.

- Jarius S, Ruprecht K, Wildemann B, et al. Contrasting disease patterns in seropositive and seronegative neuromyelitis optica: a multicentre study of 175 patients. J Neuroinflammation. 2012;9:1–17.
- Pittock SJ, Weinshenker BG, Lucchinetti CF, Wingerchuk DM, Corboy JR, Lennon VA. Neuromyelitis optica brain lesions localized at sites of high aquaporin 4 expression. Arch Neurol. 2006;63:964–8.
- 39. Matthews LA, Palace JA. The role of imaging in diagnosing neuromyelitis optica spectrum disorder. Mult Scler Relat Disord. 2013;3:284–93.

Ready to submit your research? Choose BMC and benefit from:

- fast, convenient online submission
- · thorough peer review by experienced researchers in your field
- rapid publication on acceptance
- support for research data, including large and complex data types
- gold Open Access which fosters wider collaboration and increased citations
- maximum visibility for your research: over 100M website views per year

At BMC, research is always in progress.

Learn more biomedcentral.com/submissions

