# **CASE REPORT**

# Monitoring treatment of *Taenia solium*neurocysticercosis by detection of circulating antigens: a case report

Richar Rodríguez-Hidalgo<sup>1,2\*</sup>, Arturo Carpio<sup>3,4</sup>, Erwin Van den Enden<sup>5^</sup> and Washington Benítez-Ortiz<sup>1,2</sup>

## Abstract

**Background:** Parenchymal neurocysticercosis is a frequent cause of seizures in areas endemic for *Taenia solium*. At present there is scarce data on the evolution of the levels of circulating metacestodal antigen before, during and after treatment with anthelmintic drugs.

**Case presentation:** A patient with paucisymptomatic neurocysticercosis (NCC) diagnosed by Ag-ELISA, and confirmed by MRI images, was treated with praziquantel, albendazole and dexamethasone. The level of circulating *T. solium* antigen was determined weekly. Circulating antigen disappeared from his blood within 14 days after the start of the treatment and correlated with the involution of the cysticerci in the brain shown by imaging. Seventeen years later, the patient has not shown any side effect nor symptoms related to the treatment or to NCC.

**Conclusions:** If this encouraging finding is confirmed in a larger series of patients, this technique could be used to determine parasitological cure after treatment and might complement or sometimes replace sequential MRI-imaging of the brain.

**Keywords:** Neurocysticercosis, *Taenia solium*, Treatment, Albendazole, Praziguantel

## Background

Neurocysticercosis is a frequent cause of seizures in areas endemic for *Taenia solium*, the pig tapeworm, but the infection can be asymptomatic. The treatment of this condition is controversial i.a. [1–3]. One has to balance the risks that treatment with praziquantel and/or albendazole can lead to leakage of parasite antigen with an increase in perilesional edema. The possible triggering of neurological symptoms versus the risk of neurological problems due to growing cysts in the brain is always a risk. At present, neuroimaging studies (computed tomography and nuclear magnetic resonance) are the main tools for diagnosing NCC, immunological tests are also useful for confirming diagnosis [4]. Detection of circulating parasitic antigens in serum by Ag-ELISA with

\* Correspondence: rrodriguez@uce.edu.ec

Êrwin Van den Enden is deceased

<sup>2</sup>Facultad de Medicina Veterinaria y Zootecnia, Universidad Central del Ecuador, Quito, Ecuador

Full list of author information is available at the end of the article

© The Author(s). 2019 **Open Access** This article is distributed under the terms of the Creative Commons Attribution 4.0 International License (http://creativecommons.org/licenses/by/4.0/), which permits unrestricted use, distribution, and reproduction in any medium, provided you give appropriate credit to the original author(s) and the source, provide a link to the Creative Commons license, and indicate if changes were made. The Creative Commons Public Domain Dedication waiver (http://creativecommons.org/publicdomain/zero/1.0/) applies to the data made available in this article, unless otherwise stated.

## **Case presentation**

this evolution in detail.

ment of NCC [7].

A 27-year-old male Ecuadorian observed taeniid proglottids in his stools on March 24, 2001. The date of infection was precisely known as he remembered having consumed undercooked pork in the Northern Andes on a single occasion, on December 31, 2000. This day will be regarded as day 0 (Fig. 1). He stated that he never

monoclonal antibodies has been used in clinical and field studies. The sensitivity of this test in serum for paren-

chymal NC ranges from 72 to 86% [5]. However, the

main advantage of antigen detection is its specificity for

diagnosis of multiple parasites and for monitoring the

decrease in parasite burden in response to antiparasitic

treatment [6]. This is why it has been suggested that

Ag-ELISA can be of added value for diagnosis and treat-

Since a number of years, detection of circulating *T. solium* antigen has become a possibility. The data on

how the circulating antigen evolves under treatment is

scarce [5, 6, 8-11]. We had the opportunity of studying





## **Open Access**

<sup>&</sup>lt;sup>1</sup>Instituto de Investigación en Salud Pública y Zoonosis, Universidad Central del Ecuador, Quito, Ecuador

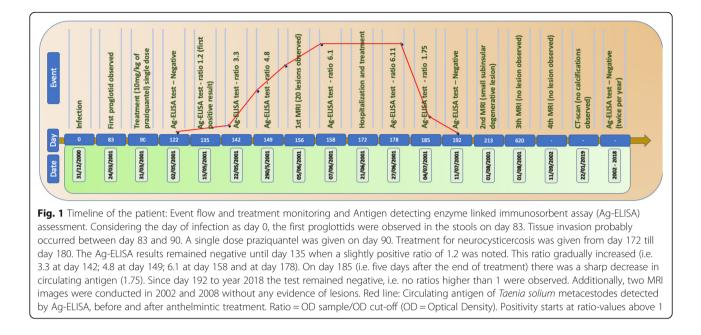

had tapeworm infections before. At the veterinary department of the "Universidad Central del Ecuador" these proglottids were identified as *T. solium*. Elimination of proglottids went on for one week. Proglottids were carefully collected and stored in Ethanol 70%.

On day 90 a single oral dose of praziquantel 10 mg/kg body weight was administered together with 5 mg of Bisacodilo (Dulcolax<sup>®</sup>) at night. Faeces were collected in a hermetic plastic bag and transported to the lab. Around 1,5 m of an expulsed tapeworm with an intact scolex was recovered. Review of the adult cestode allowed to identify it as a *T. solium* specimen which was confirmed by morphology, isoenzyme electrophoresis based on glucose phosphate isomerase (GPI-zymograms) and molecular protocols as were described by Rodríguez-Hidalgo et al. [12].

As a precaution, the patient was advised to have a check-up for cysticercosis. A B158/B60 monoclonal antibody-based sandwich ELISA was used for detecting of circulating cysticercal antigen in serum (Ag-ELISA) [13, 14], whereby the cut-off level is calculated by comparing the optical density of each sample with the mean of a series of eight negative human serum samples at a probability level of P = 0.001. The results are expressed as a ratio, i.e. values higher than one, considered as being positive [13–16]. Initially, this assay has been developed for the ante-mortem diagnosis of bovine cysticercosis, [14, 17], later-on Ag-ELISA usefulness for the diagnosis of human cysticercosis has been tested [7, 18, 19]. The Ag-ELISA performed on day 122 was negative. The patient, in the meantime developing a slight headache and living in Belgium, was referred to the outpatient department, Institute of Tropical Medicine, Antwerp. A physical examination, full blood count and biochemical profile were normal and stools for ova were negative. The retinae did not show any lesion or cysticerci. An Ag-ELISA performed on day 135 was weakly positive. The test became clearly positive on day 142. A magnetic resonance image (MRI) of the brain was taken on day 156, revealing 20 cysticerci in the supra- and infratentorial brain parenchyma (Fig. 2). The lesions were small (3–5 mm), in degenerative phase (granular-nodular). There were no mass effects, intraventricular cysts or signs of hydrocephalus.

The patient was hospitalised (the standard informed consent of the hospital was signed by the patient) and treatment with dexamethasone (tapering dose), praziquantel 3 g single dose, followed by albendazole 800 mg per day for 8 days was administered (day 172 till day 180) proposed by the physician. A second MRI image, taken on day 213 showed the near disappearance of cysticerci in the brain, with the exception of one small subinsular degenerative lesion (Fig. 3). The patient did not experience any particular symptom during treatment, but shortly after this treatment a slight temporary hepatitis was observed (blood biochemical profile), contributed to a secondary reaction to the medication. Back in Ecuador, the patient was follow-up by a physician who advised Ag-ELISA detection twice per year which were negative. In addition, two MRI and one Computed tomography scan (CT-scan) were conducted in 2002, 2008 and 2019, respectively; no lesions or calcifications were observed in these images. Seventeen years later, the patient has not shown any side effects nor symptoms related to the treatment or to NCC. No Taeniosis or

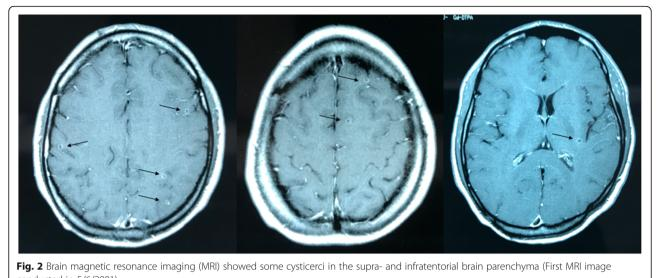

conducted in 5/6/2001)

NCC reinfection were also reported. The treatment was successful.

### **Discussion and conclusion**

Carriers of adult *T. solium* have a high risk for neurocysticercosis not only for themselves but their household members and even the community. The present case of cysticercosis is most likely a consequence of external faeco-oral self-contamination or an internal

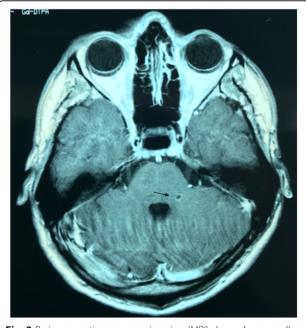

**Fig. 3** Brain magnetic resonance imaging (MRI) showed one small subinsular degenerative lesion after treatment (Second MRI image conducted in 1/8/2001)

autoinfection. Proglottids can be vomited [20] and passage through the stomach can activate the eggs. The possible role herein of the taenicidal treatment with single-dose praziquantel remains hypothetical. The date of infection (eating contaminated pork) was precisely known. The onset of the dissemination of oncospheres and development of metacestodes, and subsequently the age of the cysticercosis can be estimated to have happened in the week after the first proglottids were noticed or around the time of the initial single dose treatment was taken. One can argue that another asymptomatic cysticercosis could have been present before December 31, but this is unlikely. Since the period that gravid proglottids were produced was short, it can therefore be assumed that the Ag-ELISA allowed for the detection of metacestodes even before being fully developed. It corresponds with observations on bovine cysticercosis [13, 14]. The antigen levels became positive about 7–8 weeks after the presumed dissemination of T. solium oncospheres. This case report highlights (a) a typical incubation period for intestinal *T. solium* infection of 83 days, (b) the need for being alert for the possibility of neurocysticercosis in carriers of intestinal T. solium from endemic areas, even when treated with a single dose praziquantel, (c) the time lag of about 7 weeks between activation of oncospheres and seroconversion by Ag-ELISA, (d) the negativation of Ag-ELISA within 2 weeks of the start of treatment corresponding with cure as assessed by MRI-imaging of the brain, (e) a second screening at least two months after anthelmintic treatment of intestinal taeniosis is warranted, (f) repeated assays for circulating antigen were done twice per year until 2018 to monitor the evolution of an infection with larval T. solium and the efficacy of treatment; all tests

have been negative. The Ag-ELISA has the added advantage that the relation between positive results and the presence of living larvae is closer than by antibody detecting assays [7, 18, 19]. If these encouraging findings would be confirmed in a larger series, the use of Ag-ELISA for the detection of live cysticerci would be a valuable complement or possible alternative for MRI in cases where MRI would be too costly. In spite of the fact that the monoclonal antibodies were raised against metabolic antigens of *T. saginata* metacestodes, they crossreact with other *Taenia* spp. i.a. *T. solium* [7, 18, 19]. It remains however restricted to the genus *Taenia* [13] and to the larval stages.

#### Abbreviations

Ag-ELISA: Antigen detecting enzyme linked immunosorbent assay; CT-Scan: Compute tomography scan; GPI: Glucose Phosphate Isomerase; MRI: Magnetic Resonance Imaging; NCC: Neurocysticercosis; PCR: Polymerase Chain Reaction; RFLP: Restriction Fragment Length Polymorphism

#### Acknowledgments

This paper is dedicated to Dr. Jef Brandt and the late Dr. Erwin Van den Enden for their assiduous care and follow-up of the patient and their encouragement and editing of this paper.

#### Author' contributions

RR: Participated in drafting the article, performed and interpreted morphological, enzyme electrophoresis and molecular protocols. AC: Critically revised the work for intellectual content and assisted with the diagnosis of the case. EvdE: treated the patients, collected the patient data and drafted the article. WB: Performed the Immunodiagnostic tests and critically revised the article. All authors read and approved the final manuscript.

#### Funding

Not applicable.

#### Availability of data and materials

All data generated or analyzed during this study are included in this published article.

#### Authors' information

RR is a Researcher in Public Health and zoonosis. AC is a neurologist and Professor of Neurology. EvdE was a neurologist and professor at Tropical Medicine Institute-Belgium. WB is a professor of immunology.

#### Ethics approval and consent to participate

Not applicable.

#### Consent for publication

Written informed consent was obtained from the patient for publication of this case report and any accompanying images. A copy of the written consent is available for review by the Editor-in-Chief of this journal.

#### **Competing interests**

The authors declare that they have no competing interests.

#### **Publisher's Note**

Springer Nature remains neutral with regard to jurisdictional claims in published maps and institutional affiliations.

#### Author details

<sup>1</sup>Instituto de Investigación en Salud Pública y Zoonosis, Universidad Central del Ecuador, Quito, Ecuador. <sup>2</sup>Facultad de Medicina Veterinaria y Zootecnia, Universidad Central del Ecuador, Quito, Ecuador. <sup>3</sup>Facultad de Ciencias Médicas, Universidad de Cuenca, Cuenca, Ecuador. <sup>4</sup>G.H. Sergievsky Center,

Columbia University, New York, USA. <sup>5</sup>Department of Clinical Sciences, Institute of Tropical Medicine, Antwerp, Belgium.

#### Received: 10 April 2018 Accepted: 22 March 2019 Published online: 03 April 2019

#### References

- Pal DK, Carpio A, Sander JW. Neurocysticercosis and epilepsy in developing countries. J Neurol Neurosurg Psychiatry [Internet]. 2000 [cited 2017 Aug 29];68:137–143. Available from: http://jnnp.bmj.com/content/jnnp/68/2/137. full.pdf
- Paredes A, Sáenz P, Marzal MW, Orrego MA, Castillo Y, Rivera A, et al. Anti-Taenia solium monoclonal antibodies for the detection of parasite antigens in body fluids from patients with neurocysticercosis. Exp Parasitol [Internet]. NIH Public Access; 2016 [cited 2017 Aug 29];166:37–43. Available from: https://www.ncbi.nlm.nih.gov/pmc/articles/PMC4909511/pdf/nihms774725.pdf.
- White JAC, Coyle CM, Rajshekhar V, Singh G, Hauser WA, Mohanty A, et al. Diagnosis and Treatment of Neurocysticercosis: 2017 Clinical Practice Guidelines by the Infectious Diseases Society of America (IDSA) and the American Society of Tropical Medicine and Hygiene (ASTMH). Clin Infect Dis [Internet]. 2018;cix1084. Available from: +.
- Carpio A, Fleury A, Romo ML, Abraham R, Fandiño J, Durán JC, et al. New diagnostic criteria for neurocysticercosis: reliability and validity. Ann Neurol [Internet]. 2016;80(3):434–42 Available from: https://doi.org/10.1002/ana.24732.
- Garcia H, Parkhouse RME, Gilman RH, Montenegro T, Bernal T, Martinez SM, et al. Serum antigen detection in the diagnosis, treatment, and follow-up of neurocysticercosis patients. Trans R Soc Trop Med Hyg. 2000;94(6):673–6.
- Romo ML, Carpio A, Parkhouse RME, Cortéz MM, Rodríguez-Hidalgo R. Comparison of complementary diagnostic tests in cerebrospinal fluid and serum for neurocysticercosis. Heliyon [Internet]. Elsevier; 2018 [cited 2019 Jan 17];4(12):e00991. Available from: https://www.ncbi.nlm.nih.gov/pmc/ articles/PMC6278713/pdf/main.pdf.
- Gabriël S, Blocher J, Dorny P, Abatih EN, Schmutzhard E, Ombay M, et al. Added value of antigen ELISA in the diagnosis of neurocysticercosis in resource poor settings. PLoS Negl Trop Dis [Internet]. Public Library of Science; 2012 [cited 2017 Aug 29];6(10):e1851. Available from: https://www. ncbi.nlm.nih.gov/pmc/articles/PMC3475663/pdf/pntd.0001851.pdf.
- Nguekam AP, Zoli AP, Ongolo-Zogo P, Dorny P, Brandt J, Geerts S. Followup of neurocysticercosis patients after treatment using an antigen detection ELISA. Parasite [Internet]. EDP Sciences; 2003 27 [cited 2019 Jan 17];10(1):65–68. Available from: hhttps://www.parasite-journal.org/articles/parasite/pdf/2003/01/ parasite2003101p65.pdf
- Fleury A, Garcia E, Hernández M, Carrillo R, Govezensky T, Fragoso G, et al. Neurocysticercosis: HP10 antigen detection is useful for the follow-up of the severe patients. PLoS Negl Trop Dis [Internet]. Public Library of Science; 2013 [cited 2019 Jan 17];7(3):e2096. Available from: https://www.ncbi.nlm. nih.gov/pmc/articles/PMC3591315/pdf/pntd.0002096.pdf.
- Ranjan R, Tulika, Chand S, Agnihotri A. Solitary intramedullary cervical cysticercosis without neurological deficit: A rare case report. J Pediatr Neurosci [Internet]. 2017 [cited 2019 Jan 17];12(1):99. Available from: https:// www.ncbi.nlm.nih.gov/pmc/articles/PMC5437806/epub/JPN-12-99.epub.
- Domínguez García DI, Torres Agatón F, Rosario-Cruz R. Evaluación económica del control de garrapatas Rhipicephalus microplus en México. CIBA Rev Iberoam las Ciencias Biológicas y Agropecu. 2016;5(9):43–52.
- Rodriguez-Hidalgo R, Geysen D, Benítez-Ortiz W, Geertst S, Brandt J. Comparison of conventional techniques to differentiate between Taenia solium and Taenia saginata and an improved polymerase chain reactionrestriction fragment length polymorphism assay using a mitochondrial 12S rDNA fragment. J Parasitol. 2002;88(5):1007–11.
- Brandt JRA, Geerts S, Deken RD, Kumar V, Ceulemans F, Brijs L, et al. A monoclonal antibody-based ELISA for the detection of circulating excretorysecretory antigens in Taenia saginata cysticercosis. Int J Parasitol [Internet]. 1992 Jul [cited 2017 Aug 29];22(4):471–477. Available from: http:// linkinghub.elsevier.com/retrieve/pii/002075199290148E
- Van Kerckhoven I, Vansteenkiste W, Claes M, Geerts S, Brandt J. Improved detection of circulating antigen in cattle infected with Taenia saginata metacestodes. Vet Parasitol [Internet]. 1998 Apr [cited 2017 Aug 29];76(4): 269–274. Available from: http://linkinghub.elsevier.com/retrieve/pii/ S0304401797002264

- Praet N, Rodriguez-Hidalgo R, Speybroeck N, Ahounou S, Benitez-Ortiz W, Berkvens D, et al. Infection with versus exposure to Taenia solium: What do serological test results tell us? Am J Trop Med Hyg. 2010;83(2):413–5.
- Dorny P, Dermauw V, Van Hul A, Trevisan C, Gabriël S. Serological diagnosis of Taenia solium in pigs: no measurable circulating antigens and antibody response following exposure to Taenia saginata oncospheres. Vet Parasitol [Internet]. 2017 Aug [cited 2017 Aug 29]; Available from: http://linkinghub. elsevier.com/retrieve/pii/S0304401717303576
- Jansen F, Dorny P, Berkvens D, Van Hul A, Van den Broeck N, Makay C, et al. High prevalence of bovine cysticercosis found during evaluation of different post-mortem detection techniques in Belgian slaughterhouses. Vet Parasitol. 2017; 244:1-246
- Mwape KE, Blocher J, Wiefek J, Schmidt K, Dorny P, Praet N, et al. Prevalence of Neurocysticercosis in People with Epilepsy in the Eastern Province of Zambia. PLoS Negl Trop Dis [Internet]. Public Library of Science; 2015 [cited 2017 Aug 29];9(8):e0003972. Available from: https://www.ncbi.nlm.nih.gov/ pmc/articles/PMC4540454/pdf/pntd.0003972.pdf.
- Rodriguez S, Dorny P, Tsang VCW, Pretell EJ, Brandt J, Lescano AG, et al. Detection of Taenia solium antigens and anti-*T. solium* antibodies in paired serum and cerebrospinal fluid samples from patients with intraparenchymal or extraparenchymal neurocysticercosis. J Infect Dis [Internet]. NIH Public Access; 2009 [cited 2017 Aug 29];199(9):1345–1352. Available from: https:// www.ncbi.nlm.nih.gov/pmc/articles/PMC4059603/pdf/nihms-298508.pdf.
- Naquira C. taenia solium: biological cycle and characteristics. In: Garcia HH, Martinez S, editors. Taenia solium Taeniasis, Cysticercosis. Lima: Editorial Universo; 1999. p. 346.

#### Ready to submit your research? Choose BMC and benefit from:

- fast, convenient online submission
- thorough peer review by experienced researchers in your field
- rapid publication on acceptance
- support for research data, including large and complex data types
- gold Open Access which fosters wider collaboration and increased citations
- maximum visibility for your research: over 100M website views per year

#### At BMC, research is always in progress.

Learn more biomedcentral.com/submissions

