CASE REPORT

Open Access



Moyamoya associated with Turner syndrome in a patient with type 2 spinocerebellar ataxia-Occam's razor or Hickam's dictum: a case report

Paulo Ribeiro Nóbrega¹, Francisco Bruno Santana da Costa¹, Pedro Gustavo Barros Rodrigues¹, Thais de Maria Frota Vasconcelos¹, Danyela Martins Bezerra Soares², Jéssica Silveira Araújo³, Daniel Aguiar Dias⁴, Manoel Alves Sobreira-Neto¹, Anderson Rodrigues Brandão de Paiva^{5,6}, Pedro Braga-Neto^{1,2*}, Fernando Kok^{6,7} and Eveline Gadelha Pereira Fontenele³

Abstract

Background: Turner syndrome (TS) is a rare condition associated with a completely or partially missing X chromosome that affects 1 in 2500 girls. TS increases the risk of autoimmune diseases, including Graves' disease (GD). Moyamoya disease is a rare cerebral arteriopathy of unknown etiology characterized by progressive bilateral stenosis of the internal carotid artery and its branches. Both TS and GD have been associated with Moyamoya. Type 2 spinocerebellar ataxia (SCA2) is an autosomal dominant cerebellar ataxia caused by a CAG repeat expansion in ATXN2. We present the first case of Moyamoya syndrome in a patient with a previous diagnosis of TS and GD who tested positive for SCA2 and had imaging findings compatible with an overlap of SCA2 and Moyamoya.

Case presentation: A 43-year-old woman presented with mild gait imbalance for 2 years. Her family history was positive for type 2 spinocerebellar ataxia (SCA2). She had been diagnosed with Turner Syndrome (45,X) and Graves disease three years before. Brain MRI revealed bilateral frontal and parietal cystic encephalomalacia in watershed zones, atrophy of pons, middle cerebellar peduncles and cerebellum. MR angiography showed progressive stenosis of both internal carotid arteries with lenticulostriate collaterals, suggestive of Moya-Moya disease. Molecular analysis confirmed the diagnosis of SCA2.

Conclusions: With increased availability of tools for genetic diagnosis, physicians need to be aware of the possibility of a single patient presenting two or more rare diseases. This report underscores the modern dilemmas created by increasingly accurate imaging techniques and available and extensive genetic testing.

Keywords: Spinocerebellar ataxia, Metabolic and endocrine disorders, Genetic and inherited disorders, Chromosome disorders, Cerebrovascular malformations, Cerebrovascular diseases and cerebral circulation, Angiography

*Correspondence: pbraganeto@ufc.br

¹ Division of Neurology, Department of Clinical Medicine, Federal University of Ceará, Rua Prof. Costa Mendes, 1608 - 4° andar - Rodolfo Teófilo, Fortaleza, Ceará, Brazil

Full list of author information is available at the end of the article



Background

Turner syndrome (TS) is a rare condition associated with a completely or partially missing X chromosome that affects 1 in 2500 girls. It is characterized by hypergonadotropic hypogonadism, infertility, short stature, endocrine and metabolic disorders, as well as other medical conditions. Bicuspid aortic valve is the most common congenital heart malformation, but other

© The Author(s) 2022. Open Access This article is licensed under a Creative Commons Attribution 4.0 International License, which permits use, sharing, adaptation, distribution and reproduction in any medium or format, as long as you give appropriate credit to the original author(s) and the source, provide a link to the Creative Commons licence, and indicate if changes were made. The images or other third party material in this article are included in the article's Creative Commons licence, unless indicated otherwise in a credit line to the material. If material is not included in the article's Creative Commons licence and your intended use is not permitted by statutory regulation or exceeds the permitted use, you will need to obtain permission directly from the copyright holder. To view a copy of this licence, visit http://creativecommons.org/licenses/by/4.0/. The Creative Commons Public Domain Dedication waiver (http://creativeco mmons.org/publicdomain/zero/1.0/) applies to the data made available in this article, unless otherwise stated in a credit line to the data. cardiovascular diseases also occur. Adult women are at increased risk of hypertension, stroke, coronary artery disease, heart failure and aortic dissection [1].

Moyamoya disease is a rare cerebral arteriopathy of unknown etiology characterized by progressive bilateral stenosis of the intracranial internal carotid artery and its branches, with the concomitant development of an abnormal basal meshwork of collateral vessels that resemble a "puff of smoke" [2]. Moyamoya syndrome shows a similar angiographic pattern but is associated with different diseases and risk factors, such as neurofibromatosis type 1, autoimmune diseases, previous radiation therapy, Down syndrome, and TS [2, 3]. Diagnostic criteria for Moyamoya [4] are shown in Table 1.

TS increases the risk of autoimmune diseases. The most common are autoimmune thyroid diseases, including Graves' disease (GD), characterized by circulating autoantibodies to the thyroid-stimulating hormone receptor, leading to a hyperthyroid state. The presence of Moyamoya in Graves disease has been described in a case series of Latin American patients [3].

Type 2 spinocerebellar ataxia (SCA2) is one of the autosomal dominant cerebellar ataxias and is caused by a CAG repeat expansion in *ATXN2* resulting in progressive cerebellar ataxia and other neurological signs and symptoms, including ocular motor abnormalities. There are no previous studies reporting the association of SCA2 and Moyamoya.

We present a case of Moyamoya syndrome in a patient with a previous diagnosis of TS and GD who also had a diagnosis of SCA2 and showed imaging findings compatible with an overlap of SCA2 and Moyamoya.

Case presentation

A 43-year-old woman presented with mild gait imbalance for 2 years. She was able to walk independently without support and did not report falls. On neurological examination there was bilateral proptosis without

Table 1 Diagnostic criteria for Moyamoya disease (2021)

A. Radiological Findings

Radiological examination such as cerebral angiography is essentially mandatory for diagnosis, and at least the following findings must be present Especially in the case of unilateral lesions or lesions complicated by atherosclerosis, it is essential to perform cerebral angiography to exclude other diseases

1. Cerebral angiography

(1) Stenosis or occlusion in the arteries centered on the terminal portion of the intracranial internal carotid artery

(2) Moyamoya vessels (abnormal vascular networks) in the vicinity of the occlusive or stenotic lesions in the arterial phase

Note: Both bilateral and unilateral cases can be diagnosed as Moyamoya disease

2.MRI and MRA

Moyamoya disease can be diagnosed when all of the following findings are found on MRI and MRA (time-of-flight; TOF) using a scanner with a static magnetic field strength of 1.5 Tesla (T) or higher (3.0 T is even more useful)

(1) Stenosis or occlusion of the terminal portion of the intracranial internal carotid artery

(2) Decrease in the outer diameter of the terminal portion of the internal carotid artery and the horizontal portion of the middle cerebral artery bilaterally on heavy T2-weighted MRI

(3) Abnormal vascular networks in the basal ganglia and/or periventricular white matter on MRA

Note: When two or more visible flow voids are present in the basal ganglia and/or periventricular white matter at least unilaterally on MRI, they can be judged as representing abnormal vascular networks

Note: It is important to confirm the presence of a decrease in the outer diameter of the involved arteries on heavy T2-weighted MRI in order to differentiate atherosclerotic lesions

B. Differential Diagnosis

Moyamoya disease is a disease of unknown etiology, and similar cerebrovascular lesions associated with the following should be excluded as quasimoyamoya disease or moyamoya syndrome

(1) Autoimmune disease (SLE, antiphospholipid syndrome, polyarteritis nodosa, Sjögren syndrome, etc.),

- (2) Meningitis,
- (3) Brain tumors,
- (4) Down's syndrome,
- (5) Neurofibromatosis type 1,

(6) Cerebrovascular lesions after head irradiation

Note: Cases with hyperthyroidism can be diagnosed as moyamoya disease

Diagnostic Assessment

Moyamoya disease is diagnosed when (1) and (2) of A-1 or (1) to (3) of A-2 are met and B is excluded

ophthalmoparesis, inability to assume tandem stance and ataxic gait. Deep tendon reflexes were hyperactive bilaterally, Hoffmann and Babinski signs were present. Slow and dysmetric horizontal and vertical saccades were observed, as well as mild gaze-evoked nystagmus.

She had been diagnosed with Turner Syndrome (45,X) three years before (Fig. 1), and also had a diagnosis of Graves disease, premature ovarian failure and anxiety disorder. Her family history was positive for type 2 spinocerebellar ataxia (SCA2) (father, sister and a paternal aunt). A probable diagnosis of SCA2 was suspected based on clinical findings and family history and a brain MRI scan was ordered along with genetic testing for SCA2 by polymerase chain reaction (PCR).

Brain MRI (Fig. 2) revealed extensive bilateral frontal and parietal cystic encephalomalacia in watershed zones, atrophy of pons, middle cerebellar peduncles and cerebellum. Molecular analysis of ATXN2 revealed a 36 CAG (normal < 32) repeat expanded allele, confirming the diagnosis of SCA2. We supposed that the cerebellar and brainstem atrophy could be explained by SCA2, but we did not believe that the bilateral chronic watershed infarcts were related to this disease, and so we ordered magnetic resonance angiography (MRA) to investigate the pathogenesis of the supposedly vascular lesions. MRA showed progressive stenosis of both internal carotid arteries with lenticulostriate collaterals, suggestive of Moyamoya disease, which provided an explanation for the bilateral watershed infarcts.

Discussion and conclusions

To the best of our knowledge, this is the first report of an unusual association of four rare diseases: Moyamoya, SCA2, TS and GD. SCA2 is an autosomal dominant cerebellar ataxia which is very common in Cuba and also some parts of Brazil [5, 6]. Imaging findings include atrophy of cerebellum, medulla, pons, and superior cerebellar peduncles with volume loss in basal ganglia (thalamus, putamen, and pallidum) and corpus callosum [7].Supratentorial white matter lesions have not been reported in SCA2, but there are reports of supratentorial involvement in SCA3 and ataxia-telangiectasia [8, 9]. The bilateral "watershed" pattern in our patient suggested chronic carotid disease, which led us to perform a MRangiography, which confirmed Moyamoya. These unusual imaging findings represented an overlap between Moyamoya and SCA2.

Our patient had four simultaneous rare diseases. Prevalence of SCA2 has been estimated to be 1.5/100,000, incidence of Turner syndrome of 5.5/100.000 live births and incidence of Moyamoya has been estimated to be 0.035/100.000 [10]. Graves disease has an annual incidence of 20–50/100.000, which is higher in TS patients [11]. Thus, the independent co-occurrence of these four diseases in the same patient would be highly unlikely. It is probable that at least some of them are linked by common physiopathological mechanisms.

Turner syndrome has been known to be associated with systemic vasculopathy, predominantly diffuse arterial dilation and intimal-media thickening, including some reports of Moyamoya [2, 12]. Diffuse intimal-medial

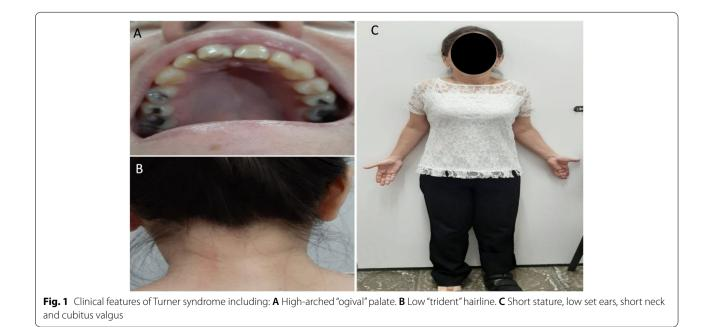

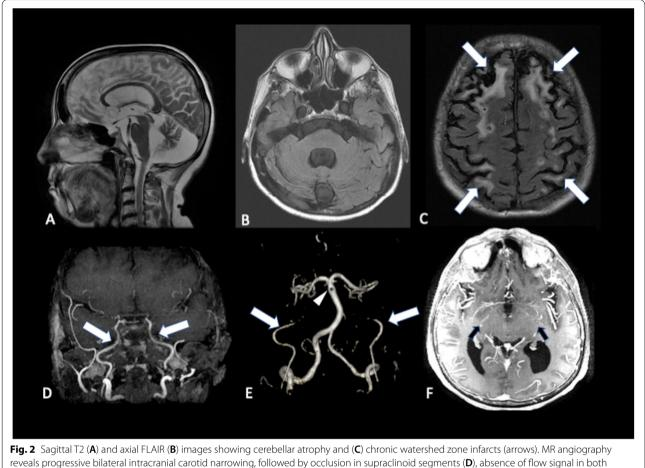

supraclinoid carotid segments (**E**) and abnormal net-like vessels resembling a "puff of smoke" (**F**)

thickening (IMT) in TS has been associated with estrogen deficiency in a study that compared women with TS, primary amenorrhea (PA) and controls and showed that TS and PA had similar IMT, reinforcing a role for estrogen deficiency. However, arterial dilation was not present in PA and was present in TS, being independent from estrogen deficit [13].

A review of all cases of aortic dissection in TS has found histological evidence of cystic medial necrosis in aortic tissue taken from patients with Marfan syndrome and TS, suggesting a common etiology for vascular abnormalities in these diseases [14]. This finding has led the authors to hypothesize that upregulation of matrix metalloproteinases and transforming growth factor beta (TGF-b) may lead to smooth muscle proliferation and disruption of the media, such as has been reported in Marfan [15].

Thyroxine toxicity and endothelial inflammation have been proposed as mechanisms for Moyamoya in GD [3]. Previous studies have hypothesized that disturbed cerebrovascular autoregulation in hyperthyroidism, vasospasm brought on by sympathetic nervous system activation, and changes in cerebral hemodynamics may be pathological mechanisms by which cerebral ischemia of Moyamoya syndrome deteriorates in a state of thyrotoxicosis [16, 17]. A study with 30 patients with intracranial artery stenoses has found stenotic lesions in the terminal portion of the internal carotid artery (ICA) in all patients with GD or elevated thyroid antibody levels [18] and suggested a correlation between immune-mediated thyroid diseases and stenosis of the terminal ICA (as was the case in the patient reported here). Additionally, a recent study revealed that patients with Moyamoya disease who did not have thyroid illness usually displayed high thyroid antibody levels [19]. It is still unclear how thyroid antibodies could lead to arterial stenosis.

Multiple factors may have contributed to this patient's arteriopathy. Since many genetic and clinical conditions are associated with Moyamoya, the cause-and-effect relationship between Moyamoya and specific diseases is difficult to establish. The actual frequency of association between these diseases is difficult to estimate, but we have found 4 previous reports of Moyamoya in TS patients [2, 12, 20, 21], as well as 78 reports of Moyamoya associated with Graves disease. Moreover, Graves disease occurs in up to 1.7% of patients with Turner syndrome. Therefore, we believe that at least TS, GD and Moyamoya are not independent events and have a pathological link.

Given the evidence for a mechanistic association of TS, GD and Moyamoya, bayesian inference suggests two possible hypotheses [22]. First, SCA2 is an independent event, and the probability of such an occurrence would be estimated by multiplying the prevalence of SCA2 (1.5/100,000) by that of TS+GD+moyamoya (which is hard to estimate, as there are no previous reports of this particular association). In the second hypothesis SCA2 would share mechanisms with Moyamoya. In that case we would have to study possible correlations between SCA2 and systemic vasculopathy to look for a link. To the best of our knowledge, no previous reports of vasculopathy associated with SCA2 have been reported. This is probably a fortuitous association, given the rarity of reports and absence of a proposed pathophysiological mechanism for vasculopathy in SCA2. Moreover, TS and SCA2 are definitely independent events, as TS is a de novo disease and SCA2 is inherited, and TS is known to be associated with Moyamoya.

The main limitation of this study is the fact that it is a single case report and, as such, is not able to establish clear associations between these diseases.

With increased availability of tools for genetic diagnosis, including Next-Generation Sequencing (NGS) and commercial spinocerebellar ataxia panels, physicians need to be aware of the possibility of a single patient presenting two or more rare diseases, which might be associated with the same mutation or not, as was the case in our patient. This report underscores the modern dilemmas created by increasingly accurate imaging techniques and availability of extensive genetic testing. It is indeed a brave new world, and some cases may not adhere to Occam's razor, but to Hickam's dictum: patients may have as many diseases as they please [23].

Abbreviations

GD: Graves' Disease; MD: Moyamoya Disease; SCA: Spinocerebellar Ataxia; SCA2: Type 2 Spinocerebellar Ataxia; ST: Turner syndrome.

Acknowledgements

The author Pedro Braga Neto received funding from the Brazilian National Council for Scientific and Technological Development (CNPq) as research grant funding (Productivity scholarship).

Authors' contributions

FBSC, PRN: Data curation, Writing- Original draft preparation; PRN: Writing; Reviewing and editing; PGBN, TMFV, DMBS, JSA, DAD: Data curation, data extraction, reviewing and formatting; PRN, MASN, ARBP, FK, PBN, RVPF: Supervision, Reviewing and formatting; Conceptualization, Methodology. All authors read and approved the final manuscript.

Funding

We received no funding for this study.

Availability of data and materials

All materials and data used in this study will be made available upon request.

Declarations

Ethics approval and consent to participate

Written informed consent was obtained from the patient for participation and publication of this case and any accompanying images. Her parents also agreed with the study.

Consent for publication

Written informed consent was obtained from the patient for publication of this case and any accompanying images. Her parents also agreed with the study.

Competing interests

The authors declare that they have no competing interests.

Author details

¹ Division of Neurology, Department of Clinical Medicine, Federal University of Ceará, Rua Prof. Costa Mendes, 1608 - 4° andar - Rodolfo Teófilo, Fortaleza, Ceará, Brazil. ²Center of Health Sciences, Ceará State University, Fortaleza, Brazil. ³ Division of Endocrinology and Metabology, Department of Clinical Medicine, Federal University of Ceará, Fortaleza, Brazil. ⁴ Division of Radiology, Federal University of Ceará, Fortaleza, Brazil. ⁵ Department of Neurology, São Rafael Hospital, Rede D'Or São Luiz, Salvador, Brazil. ⁶ Department of Neurology, Clinics Hospital of the University of São Paulo Medical School, São Paulo, Brazil. ⁷ Mendelics Genomic Analysis, São Paulo, Brazil.

Received: 27 January 2022 Accepted: 5 October 2022 Published online: 08 October 2022

References

- Gravholt CH, Viuff MH, Brun S, Stochholm K, Andersen NH. Turner syndrome: mechanisms and management. Nat Rev Endocrinol. 2019;15(10):601–14. https://doi.org/10.1038/s41574-019-0224-4.
- Spengos K, Kosmaidou-Aravidou Z, Tsivgoulis G, Vassilopoulou S, Grigori-Kostaraki P, Zis V. Moyamoya syndrome in a Caucasian woman with Turner's syndrome. Eur J Neurol. 2006;13(10):e7–8. https://doi.org/10. 1111/j.1468-1331.2006.01417.x.
- Shah NH, Khandelwal P, Gordon-Perue G, Shah AH, Barbarite E, Ortiz G, et al. Acute Thyrotoxicosis of Graves Disease Associated with Moyamoya Vasculopathy and Stroke in Latin American Women: A Case Series and Review of the Literature. World Neurosurg. 2016;92:95–107. https://doi. org/10.1016/j.wneu.2016.04.122.
- Kuroda S, Fujimura M, Takahashi J, Kataoka H, Ogasawara K, Iwama T, et al. Research Committee on Moyamoya Disease (Spontaneous Occlusion of Circle of Willis) of the Ministry of Health, Labor, and Welfare, Japan. Diagnostic Criteria for Moyamoya Disease - 2021 Revised Version. Neurol Med Chir (Tokyo). 2022 May 25. https://doi.org/10.2176/jns-nmc.2022-0072. Epub ahead of print. PMID: 35613882.
- Velázquez-Pérez L, Rodríguez-Labrada R, García-Rodríguez JC, Almaguer-Mederos LE, Cruz-Mariño T, Laffita-Mesa JM. A comprehensive review of spinocerebellar ataxia type 2 in Cuba. Cerebellum. 2011;10(2):184–98. https://doi.org/10.1007/s12311-011-0265-2 PMID: 21399888.
- de Castilhos RM, Furtado GV, Gheno TC, Schaeffer P, Russo A, Barsottini O, et al. Spinocerebellar ataxias in Brazil–frequencies and modulating effects of related genes. Cerebellum. 2014;13(1):17–28. https://doi.org/10.1007/ s12311-013-0510-y PMID: 23943520.
- Nigri A, Sarro L, Mongelli A, Pinardi C, Porcu L, Castaldo A, et al. Progression of cerebellar atrophy in spinocerebellar ataxia type 2 gene carriers: a longitudinal MRI study in preclinical and early disease stages. Front Neurol. 2020;11:616419. https://doi.org/10.3389/fneur.2020.616419.
- Lin DDM, Barker PB, Lederman HM, Crawford TO. Cerebral Abnormalities in Adults with Ataxia-Telangiectasia. Am J Neuroradiol. 2014;35(1):119–23. https://doi.org/10.3174/ajnr.A3646.

- Wang P-S, Wu Y-T, Wang T-Y, Wu H-M, Soong B-W, Jao C-W. Supratentorial and Infratentorial Lesions in Spinocerebellar Ataxia Type 3. Front Neurol. 2020;11:124. https://doi.org/10.3389/fneur.2020.00124.
- Orphanet. Prevalence of rare diseases: bibliographic data. Orphanet Rep Ser Rare Dis Collect. 2021;1 January:1–94 https://www.orpha.net/orphacom/ cahiers/docs/GB/Prevalence_of_rare_diseases_by_alphabetical_list.pdf.
- 11. Smith TJ, Hegedüs L. Graves' Disease. N Engl J Med. 2016;375(16):1552–65. https://doi.org/10.1056/NEJMra1510030.
- Ajimi Y, Uchida K, Kawase T, Toya S. A case of Turner's syndrome associated with moyamoya disease. No Shinkei Geka. 1992;20(9):1021–4 https://pubmed.ncbi.nlm.nih.gov/1407355/. Accessed 28 Dec 2021.
- Ostberg JE, Donald AE, Halcox JP, Storry C, McCarthy C, Conway GS. Vasculopathy in Turner syndrome: arterial dilatation and intimal thickening without endothelial dysfunction. J Clin Endocrinol Metab. 2005;90(9):5161–6. https://doi.org/10.1210/jc.2005-0677 Epub 2005 Jun 28 PMID: 15985480.
- Carlson M, Silberbach M. Dissection of the aorta in Turner syndrome: two cases and review of 85 cases in the literature. J Med Genet. 2007;44(12):745–9. https://doi.org/10.1136/jmg.2007.052019 Epub 2007 Sep 14. PMID: 17873120; PMCID: PMC2652808.
- Robinson PN, Arteaga-Solis E, Baldock C, Collod-Beroud G, Booms P, De Paepe A, et al. The molecular genetics of Marfan syndrome and related disorders. J Med Genet. 2006;43(10):769–87. https://doi.org/10.1136/jmg. 2005.039669 Epub 2006 Mar 29. PMID: 16571647; PMCID: PMC2563177.
- Tendler BE, Shoukri K, Malchoff C, et al. Concurrence of Graves' disease and dysplastic cerebral blood vessels of the moyamoya variety. Thyroid. 1997;7:625–9.
- Suzuki S, Mitsuyama T, Horiba A, Fukushima S, Hashimoto N, Kawamata T. Moyamoya disease complicated by Graves' disease and type 2 diabetes mellitus: report of two cases. Clin Neurol Neurosurg. 2011;113:325–9.
- Tanaka M, Sakaguchi M, Yagita Y, Gon Y, Yoshikawa K, Takahashi T, et al. Thyroid antibodies are associated with stenotic lesions in the terminal portion of the internal carotid artery. Eur J Neurol. 2014;21(6):867–73. https://doi.org/10.1111/ene.12397 Epub 2014 Mar 6 PMID: 24602238.
- Kim SJ, Heo KG, Shin HY, et al. Association of thyroid autoantibodies with moyamoya-type cerebrovascular disease: a prospective study. Stroke. 2010;41:173–6.
- Manjila S, Miller BR, Rao-Frisch A, Otvos B, Mitchell A, Bambakidis NC, et al. Moyamoya Disease Associated with Asymptomatic Mosaic Turner Syndrome: A Rare Cause of Hemorrhagic Stroke. J Stroke Cerebrovasc Dis. 2014;23(5):1242–4. https://doi.org/10.1016/j.jstrokecerebrovasdis.2013.07.038.
- Jagannath AD, Rastogi U, Spooner AE, Lin AE, Agnihotri AK. Aortic dissection and Moyamoya disease in Turner syndrome. Am J Med Genet Part A. 2010;152A(8):2085–9. https://doi.org/10.1002/ajmg.a.33539.
- Westbury CF. Bayes' Rule for Clinicians: An Introduction. Front Psychol. 2010;1:192. https://doi.org/10.3389/fpsyg.2010.00192.
- Mani N, Slevin N, Hudson A. What Three Wise Men have to say about diagnosis. BMJ. 2011;343:d7769. https://doi.org/10.1136/bmj.d7769.

Publisher's Note

Springer Nature remains neutral with regard to jurisdictional claims in published maps and institutional affiliations.

Ready to submit your research? Choose BMC and benefit from:

- fast, convenient online submission
- thorough peer review by experienced researchers in your field
- rapid publication on acceptance
- support for research data, including large and complex data types
- gold Open Access which fosters wider collaboration and increased citations
- maximum visibility for your research: over 100M website views per year

At BMC, research is always in progress.

Learn more biomedcentral.com/submissions

